KNEE (SL SHERMAN, SECTION EDITOR)

Surgical management of osteochondritis dissecans of the knee

Brandon J. Erickson • Peter N. Chalmers • Adam B. Yanke • Brian J. Cole

Published online: 3 February 2013 © Springer Science+Business Media New York 2013

Abstract Osteochondritis dissecans of the knee primarily affects subchondral bone, with a secondary effect on the overlying articular cartilage. This process can lead to pain, effusions, and loose body formation. While stable juvenile lesions often respond well to nonoperative management, unstable juvenile lesions, as well as symptomatic adult lesions, often require operative intervention. Short-term goals focus on symptomatic relief, while long-term expectations include the hope of preventing early-onset arthritis. Surgical options include debridement, loose body removal, microfracture, arthroscopic reduction and internal fixation, subchondral drilling, osteochondral autograft or allograft transplantation, and autologous chondrocyte implantation. Newer single-stage cell-based procedures have also been developed, utilizing mesenchymal stem cells and matrix augmentation. Proper treatment requires evaluation of both lesional (size, depth, stability) and patient (age, athletic level) characteristics.

Keywords Osteochondritis dissecans · Knee · Microfracture · Osteochondral autologous transplant · Drilling · Internal fixation · Allograft · Autologous chondrocyte implantation · Loose body · Surgical treatment · Cartilage

B. J. Erickson (⊠) · P. N. Chalmers · A. B. Yanke · B. J. Cole 1611W. Harrison St, Chicago, IL 60612, USA e-mail: berickso.24@gmail.com

P. N. Chalmers e-mail: p.n.chalmers@gmail.com

A. B. Yanke e-mail: basworth@mac.com

B. J. Cole e-mail: bcole@rushortho.com

Introduction

Osteochondritis dissecans (OCD) is an idiopathic disorder primarily affecting subchondral bone that results in destabilization of the affected subchondral bone and its overlying articular cartilage [1.., 2.., 3.., 4-6]. While lesions can occur in the elbow, ankle, and wrist, the most common site of involvement is the knee [7–9]. Specifically, the medial femoral condyle (70 %-80 %), lateral femoral condyle (15 %-20 %), and patella (5 %-10 %) are the common locations within the knee [10, 12]. OCD is twice as common in males, with bilateral lesions present in 12 %-30 % of cases [1.., 7, 11-15]. The incidence of lesions in asymptomatic patients has been demonstrated to be 0.015 %-0.03 %; therefore, the examiner must determine whether the lesion in question is the cause of the patient's pain [16••]. Arthroscopic evidence of OCD lesions is present in 1.2 % of patients with mechanical symptoms and unexplained effusions [13, 16., 17]. Patients with evidence of a discoid lateral meniscus have an increased incidence of OCD lesions at 11 % [18, 19], likely secondary to repetitive microtrauma. The true incidence and prevalence may be underestimated, since many lesions are asymptomatic and diagnosed incidentally [20]. Many authors believe the incidence of OCD has been increasing in younger populations, which some attribute to earlier, more competitive participation in sports [16••, 21, 22].

Although OCD was first described over 100 years ago, there is no consensus on its etiology. Although the original nomenclature suggested a primary role for inflammation in OCD, histologic evidence has failed to support this theory [23]. Most authors now believe OCD to be due to repetitive microtrauma, although the etiology is likely multifactorial, with contributions from vascular insufficiency, genetic predisposition, ossification abnormalities, or endocrine dysfunction [1••, 2••, 3••, 4, 5, 24, 25]. As an example of repeat microtrauma, impingement of the tibial spine upon the lateral aspect of the medial femoral condyle with internal rotation has been suggested as a contributing factor to frequent lesions in this location. In particular, shear stress on the condyle from the tibial spine during high-impact sports ultimately may contribute to OCD formation [7, 25].

OCD lesions are generally divided into two main categories: juvenile (open physes) and adult (closed physes). This classification is important, since the treatment and prognosis of juvenile and adult OCD differ greatly. Most juvenile cases of OCD will heal well with nonoperative treatment, whereas adult OCD often necessitates surgical intervention [10, 26].

Clinical evaluation

The clinical presentation of OCD is nonspecific. It commonly presents with activity-exacerbated pain [27] and effusions [13, 20, 28]. Mechanical symptoms such as locking or catching may signify the presence of a loose body or advanced disease [3., 13, 20, 29]. Thigh atrophy has also been reported as a reliable late finding, with OCD secondary to thigh disuse [6, 25, 30]. On examination, 23 %-44 % of patients may have a joint effusion, and between 40 % and 70 % can have point tenderness over the affected femoral condyle [11, 14, 27]. Select patients may have gait abnormalities such as obligate external rotation of the tibia to avoid impingement of the tibial spine on the lateral aspect of the medial femoral condyle [13, 25]. A similar phenomenon can be elicited on physical examination with the Wilson test [31], in which the examiner extends the knee from 90° to 30° against resistance while internally rotating the tibia. The test is considered positive when symptoms are reproduced by internal rotation and relieved by external rotation [6, 7]. While the sensitivity and specificity for this test are unknown, previous authors have anecdotally found it to be nondiagnostic [32].

Imaging

All patients should initially be evaluated with plain radiographs including weight-bearing anteroposterior, lateral, and Merchant views of the knee. A posteroanterior view at 45° of flexion, the Rosenberg view, is particularly useful for visualization of posterior femoral condyles. Radiographs can be used to determine lesion size, location, stability, and physeal status [7, 13, 25]. The typical radiographic pattern is a radiolucent line separating the defect from the epiphysis with an accompanying region of sclerosis. Bilateral lesions have been reported in 12 %–30 % of cases [14], and some authors recommend routine radiographic evaluation of the contralateral knee in all patients, while others limit this practice to skeletally immature patients [20, 25, 28, 33–35].

Most lesions require evaluation with magnetic resonance imaging (MRI) for full characterization, with T2 sequences being the most demonstrative [28, 36-38]. The De Smet criterion has been widely used, although its accuracy has been debated (Table 1). The original description reported 97 % sensitivity and 100 % specificity in determining fragment stability, where criterion 1 was present in 72 % of unstable lesions and criteria 2-4 were seen in 22 %-31 % of unstable lesions (Fig. 1a-d) [39]. While the sensitivity of MRI in determining lesion stability for both adults and juveniles has consistently been reported at 97 %-100 % [16., 39, 40], the specificity of MRI has been quoted as 11 %-55 % [16••, 40, 41]. in juveniles versus 100 % in adults. This variation is likely due to differences in arthroscopic grading and patient population. However, lesional appearance on MRI inconsistently correlates with arthroscopic appearance and clinical symptoms [28, 36, 39, 42-44]. For instance, Samora et al. demonstrated only a 62.1 % agreement between Diapola's MRI and Guhl's arthroscopic grading for juvenile OCD [41].

Magnetic resonance arthrography and computed tomography (CT) are rarely used to evaluate OCD. While Kramer et al. reported an improvement in diagnostic accuracy from 57.4 % to 100 % in adults, using intraarticular gadolinium [45], others have been unable to reproduce these claims [46]. In patients with significant osseous defects, CT may be useful for lesion characterization and surgical planning, but it is not useful in determining lesional stability [20, 25].

The role of imaging for assessing outcomes of patients postoperatively is controversial. While some studies have found a strong correlation between postoperative imaging and clinical outcome [2••, 3••, 5, 47, 48••, 49, 50], others have been unable to substantiate this relationship [51–53]. The American Academy of Orthopedic Surgeons (AAOS) Clinical Practice Guidelines (CPG) from 2012 came to a consensus agreement that patients who remained symptomatic after OCD treatment should undergo reexamination with plain radiographs and, possibly, MRI [54].

Treatment decision making

The goal of knee OCD treatment, both nonoperative and operative, is to obtain a functional, painless knee [1••, 21, 55]. Factors that determine whether operative intervention is indicated include physeal status, fragment stability, presence of a loose body, the patient's goals

Table 1 De Smet magnetic resonance imaging criteria for determining osteochondritis dissecans (OCD) fragment stability [39]

- 1. A thin line of high signal intensity measuring 5 mm or more in length at the interface between the OCD lesion and the underlying bone
- 2. A discrete, round area of homogeneous high signal intensity 5 mm or more in diameter beneath the lesion
- 3. A focal defect with a width of 5 mm or more in the articular surface of the lesion
- 4. A high signal intensity line traversing the articular cartilage and subchondral bone plate into the lesion

and level of demand, and the size, stage, and depth of the lesion. Patients with juvenile OCD without a loose body can initially be managed nonoperatively due to the significant percentage of these patients that will heal spontaneously [7, 10, 25, 27, 30]. In a natural history study where 24 children with 31 OCD lesions of the knee were treated solely with activity modification, Sales de Gauzy et al. found complete resolution of pain at an average of 8 months without any evidence of osteoarthritis at an average of 5 years follow-up [27]. Linden evaluated 58 patients with juvenile OCD at a mean follow-up of 33 years from diagnosis and found that patients did not show early signs of osteoarthritis. However, those with adult OCD showed an onset of arthritis 10 years earlier than average [55]. Operative treatment is recommended in these adult patients to reduce symptoms related to the fragment or defect. This may have the added benefit of joint protection, although no studies to date have clearly demonstrated risk reduction in the long-term development of osteoarthritis with surgical treatment of adult OCD.

The method of treatment is based on both patient and lesion characteristics (Fig. 2). The treatment of unstable and

Fig. 1 a Coronal T2-weighted magnetic resonance image (MRI) shows a high signal intensity line (arrowheads) beneath the lesion [81]. b OCD of lateral femoral condyle with two signs of instability: Sagittal T2-weighted MRI shows a high signal intensity line (straight arrow; criterion 1) and a cystic area (curved arrow; criterion 2) beneath fragment [39]. c Unstable osteochondritis dissecans of the medial femoral condyle: This T2-weighted sagittal MRI image shows a large focal defect (arrow) in the weight-bearing portion of the articular surface [39]. d This sagittal T2-weighted MRI image shows a posterior cartilage fracture (arrow) [81]

displaced lesions is not guided by physeal status. Conversely, the treatment of stable lesions is based upon physeal status—specifically, that skeletally immature patients should be allowed a trial of conservative treatment for stable lesions.

Nonoperative treatment

Nonoperative treatment includes activity modification, weight-bearing limitation, anti-inflammatory medications, and a brief period of immobilization, all of which are structured to allow healing of the subchondral bone. More than 16 weeks of immobilization should be avoided, since this can lead to stiffness, atrophy, and cartilage degeneration and can interfere with healing [13, 25]. The AAOS CPGs were unable to specifically recommend any one particular nonoperative treatment option (casting, bracing, etc.) over another [28]. Contemporary treatment involves activity restriction with less emphasis on true immobilization given the detrimental effects immobilization has on periarticular tissues and surrounding muscle mass. Failure of nonoperative treatment is generally considered to be insufficient

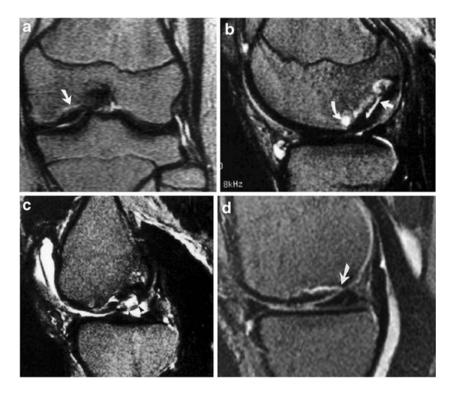

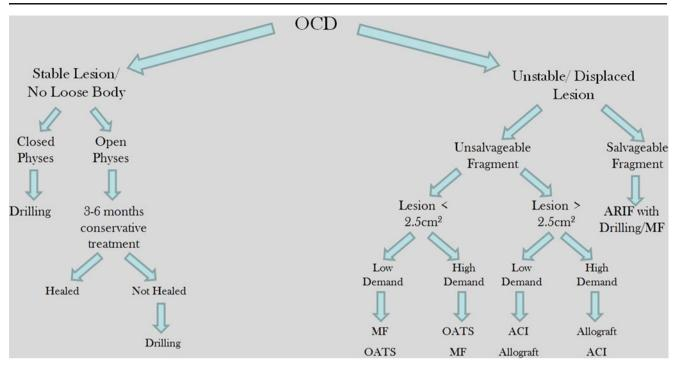

Fig. 2 Algorithm for treating knee osteochondritis dissecans. *Left*: Decision tree for stable lesions with no loose body present. *Right*: Framework for unstable/displaced lesions

symptom resolution at 3–6 months. If, at that time, the symptoms do not resolve or are not progressing steadily toward resolution, operative intervention should be considered [30]. Conservative treatment longer than 5 months from diagnosis should be avoided if possible, since Gudas et al. found worse outcomes in patients with a longer duration of preoperative symptoms [48••].

Operative treatment

While a variety of surgical options exist, no one method has emerged as the standard of care. Surgical treatment can be divided into the following categories: palliative, reparative, restorative, and reconstructive techniques. Palliative treatment largely consists of loose body removal, lesion debridement, or lesion excision and is typically combined with another technique. Although the AAOS CPGs on unsalvageable fragments are inconclusive, they recommend that both adult and juvenile patients with salvageable lesions be offered surgery [54]. Reparative techniques include direct repair/fixation of the osteochondral fragment, as well as those that attempt to generate fibrocartilage. Restorative techniques aim to restore hyaline cartilage and typically involve some level of cellular, chemical, or matrix-related augmentation. Finally, reconstructive techniques involve osteochondral grafting, where hyaline cartilage with underlying bone is

implanted into the defect (Fig. 3). Regardless of the treatment type, the 2012 AAOS CPGs recommend that patients who receive surgical treatment should be offered physical therapy [54].

Palliative

Removal of loose body Osteochondral fragments can become detached and cause pain, locking, and catching. Removal generally provides excellent relief from mechanical symptoms, although it does not address the source lesion

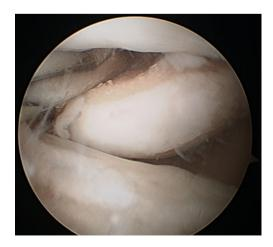

Fig. 3 Arthroscopic view of osteochondritis dissecans fragment with awl between fragment and underlying bone

and, thus, results are mixed. Pascual-Garrido et al. showed good results in nine patients, with only one failure for small (2.11 cm²) adult OCD lesions, at an average of 4 years after loose body removal [56••]. Lim et al. [53] reported on 28 knees and demonstrated significant improvement in the Lysholm score, although they saw evidence of degenerative changes in the affected compartments during the third and fourth decades of life.

These studies demonstrate the efficacy of this technique in providing palliation; however, long-term follow-up (2-20 years) has been rated as fair or worse in up to 75 % of patients [50, 57]. Loose fragment removal can provide good initial pain and symptomatic relief but does not seem to have a long-lasting therapeutic effect (Table 2). A debridement or chondroplasty would seem to produce similar results. Thus, unless the defect is $<2 \text{ cm}^2$, loose body excision combined with a reparative, restorative, or reconstructive technique to address the lesion itself should be considered on the basis of the interpretation of the long-term follow-up data. In reality, many patients feel normal following fragment removal and are reluctant to undergo secondary reconstructive procedures until they become symptomatic, especially because the true preventative value of early reconstruction on delaying or preventing the onset of late degenerative changes is unknown.

Reparative

Arthroscopic/open reduction and internal fixation Detached or hinged OCD fragments can be reduced arthroscopically and fixed with bioabsorable or nonabsorbable pins, nails, or screws. Fragment reduction is preceded by lesional debridement, curettage, and microfracture. After reduction and fluoroscopic confirmation of appropriate positioning, the lesion is provisionally fixed with a K-wire perpendicular to the lesion. Posterior lesions require increased knee flexion for this technique. The authors employ a cannulated system with metal screws ranging from 1.5 to 2.7 mm to achieve interfragmentary compression. Overtightening should be avoided to prevent fragment fracture (Fig. 4). The knee should be ranged after insertion to ensure that the fixation device is buried to prevent damage to the opposing tibial articular cartilage. If significant bone loss is present, preventing congruent fragment reduction, autologous tibial or iliac crest bone graft can be utilized [58]. Typically, metallic and nonabsorbable fixation devices are removed 8 weeks postoperatively to prevent future complication. Often this follows a period of protected weight bearing and use of continuous passive motion (CPM). Removal of cannulated screws can be aided by insertion of the guidewire first to avoid stripping the screw. After hardware removal, the area should be probed to examine stability, and loose fragments can be removed at that time. Removal of the hardware affords the surgeon the opportunity of an early second look arthroscopy to assess lesion healing prior to return to full activity. Return to higher impact activities is generally delayed another 8–12 weeks to ensure solid osseous union.

While bioabsorable implants do not require a second surgery for removal, complications include breakage and foreign body reaction with osteolysis and aseptic synovitis [59]. Increased nonunion rates, up to 33 %, have also been reported with bioabsorable devices [3••]. Weckstrom et al. [5] found significantly better radiographic and functional outcomes in patients arthroscopically treated with bioabsorable nails (73 % healing), as compared with bioabsorable pins (35 % healing). The barbed nature of the nails may provide better compressive forces and, thus, lead to superior healing [4]. However, it is the authors' preference to use nonabsorbable devices, including a minimum of two differentially pitched small-diameter metallic screws buried to the level of the subchondral plate.

Overall, this technique is preferred, since it preserves chondrocyte viability and provides excellent clinical outcomes. Specifically, fixed OCD fragments demonstrate decreased chondrocyte viability of only 4 %, as compared with native cartilage [60]. Prospective studies evaluating arthroscopic reduction and internal fixation have demonstrated significant improvements in several validated outcome scores [56••]. The literature supports this technique in unstable/displaced lesions of varying sizes with salvageable fragments.

Drilling This technique is recommended in stable lesions less than 2.5 cm². The goal of drilling is to stimulate the subchondral bone and, thus, create vascular channels from the underlying marrow, promoting the healing response. Subchondral lesions can be addressed through either a transarticular (antegrade) or a transphyseal (retrograde) approach. No current literature exists to suggest superiority of one technique over another [20]. Care should be taken to avoid intraoperative fragment dislodgement or fragmentation. Benefits of the transarticular method include avoidance of the physis and relative technical ease. An arthroscopically visualized 0.45mm K-wire is inserted through an anteriomedial portal for a medial condylar lesion or an anterolateral portal for a lateral condylar lesion and is used to perforate the lesion via multiple entry points. Emergence of blood and adipose droplets from the drill holes confirms adequate depth of penetration. Disadvantages to this approach include more difficult access to posterior lesions

Table 2 Synops	sis of the last 10 years	of literat	ure regarding surgical	Synopsis of the last 10 years of literature regarding surgical management of knee osteochondritis dissecans	chondritis disse	cans	
Treatment	Study	# Patients	Defect area/depth	Average age in years / % open physes	Follow Up	Type of Follow Up (scoring system)	Miscellaneous
ACI	Cole et al. [69]	32	A= 5.4 cm ² D = -	30.5 / 12.5 %	43.2 months	43.2 months Post-Op Modified Cincinati: 6.8	
	Ochs et al. [2••]	26	$A = 5.3 \text{ cm}^2$ $D = 8.7 \text{ mm}$	29.2 / 0 %	39.8 months	Avg Post-Op Lysholm: 76.9 % excellent/good Avg Post-Op IKDC: 78.4 Avg Post-Op Tegner: 4.6	Bone Graft
	Peterson et al. [70••]	58	$A = 5.7 \text{ cm}^2$ $D = 7.8 \text{ mm}$	26.4 / 60 %	5.6 years	Avg Post-Op Modified Cincinatti: 9.8 Avg Post-Op Tegner-Wallgren: 10.2	51 ACI 7 Sandwich technique (when depth > 8-10 mm)
	Steinhagen et al. [15]	21	$A = 6.57 \text{ cm}^2$ D = -	29.33 / 0 %	36 months	Median Post-Op Lysholm: 90.14 Avg Post-Op IKDC: 70.29 Post-Op Clinical Grading Score: 85.7 % excellent/good	Bone Graft
	Vijayan et al. [71]	14	$A = 7.2 \text{ cm}^2$ $D = \ge 8 \text{ mm}$	23.6 / -	5.2 years	Avg Post-Op Modified Cincinati: 82.8 Avg Post-Op VAS: 1.7	Bone Graft
OATS	Ollat et al. [75]	142	$A = 1.7 \text{ cm}^2$ $D = -$	26 / 0 %	8 years	Avg Post-Op IKDC score: 76.4 Hughston: 73.3 % excellent/good	open and arthroscopic
	Miniaci [76]	20	A = - D = -	14.3 / 55 %	3.4 years	IKDC Post: 95 % normal, 5 % nearly normal VAS Post: 0	Mosacioplasty with dowels as biologic splint
	Navarro et al. [81]	11	A = - D = -	16 / 63.63 %	48 months	Hughston: 90.9 % excellent/good	
ARIF/ORIF	Magnussen et al. [4]] 12	$A = 3.5 \text{ cm}^2$ $D = -$	19.2 / 42 %	9.2 years	Mean KOOS: Pain: 87.8, other symptoms: 81.8; ADL: 93.1 sports & recreation: 74; QOL: 61.9	metal screws
	Weckstrom et al. [5]] 28	A = Pin: 461 mm2 $A = Nail: 426 mm2$ $D (both) = -$	Pin: 20 / 0 % Nail: 21 / 0 %	5.4 years	Median VAS (Pin): 3.5 Median VAS (Nail): 1.5	 19 ARIF w/ bioabsorable pins 11 ARIF w/ bioabsorable nails Implants: 19 pins. 11 nails
	Lintz et al. [82]	L	$A = 528 mm^2$ (median) D = -	21 (median) / 0 %	27 months	Median Post Op Hughston: 4 Median Post-Op IKDC: 78 %	metal screws and bone graft
	Millington et al. [3••]	18	$A = 24 \times 22 mm$ D = -	19 / 0 %	59 months	Avg Post-Op Lysholm (failures): 78.5; Avg Post-Oop Lysholm (non-failures): 88.3 Avg Post-Op IKDC (failures): 68.6 Avg Post-Op IKDC (non-failures): 89	 ARIF w/ bioabsorable implants ORIF w/ bioabsorable implants Implants: 11 nails, 3 pins, 2 darts, 1 screw, 1 screw & dart
Drilling	Lim et al. [53]	23	$A = 2.1 \text{ cm}^2$ $D = -$	27 / 0 %	14 years	Avg Post-Op Lysholm: 87.3 Median Post-Op Tegner: 5 Hughston: 68 % excellent/good	Excision of Loose Body & subchondral drilling w/ K-wire
	Yonetani et al. [51]	18	$A = 2.7 \text{ cm}^2$	12 / 100 %	30 months	Avg Post-Op Lysholm: 99.5	Antegrade Drilling

 $\underline{\textcircled{O}}$ Springer

Treatment Study					:		
Louis		# Patients	Defect area/depth	Average age in years / % open physes	Follow Up	Type of Follow Up (scoring system)	Miscellaneous
	Louisia et al. [47]	24	D = - $A = Juvenile:$ 6.04 cm ³ $A = A hult: 6.60 cm3$	Juvenile: 13.8 / 100 % Adult: 70.8 / 0 %	9 years	Hughston Juvenile: 82 % excellent/good, 6 % fair, 12 % poor Hubston Adult: 50 % cood 50 % poor	Antegrade Drilling
	-	8	D (both) = -	0/ 0 / 0.07	c		-
Koch	Kocher et al. [83]	23	$A = 18 \text{ cm}^2$ D = -	12.3 / 100 %	3.9 years	Avg Post-Op Lysholm: 92.8	Transarticular arthroscopic drilling
Excision Wrigh	Wright et al. [50]	17	A = - D = -	26 / 0 %	8.9 years	Hughston: 35 % good/excellent	
One-Stage Cell Vanni Based Procedure	Vannini et al. [49]	6	$A = 4.6 \text{ cm}^3$ $D = -$	16 / 100 %	3 years	Avg Post-Op IKDC: 96.5	
Buda	Buda et al. [72]	20	A = - D = -	-/ 0 %	29 months	Avg Post-Op IKDC: 90.4 Avg Post-Op KOOS: 93.3	
Bone Cartilage Stone Paste Graft	Stone et al. [73]	125	$A = 28.6 \text{ cm}^2$ $D = -$	46 / 0 %	51.5 months	IKDC and Tegner scores all significantly increased	
Osteochondral Kon e Scaffold	Kon et al. [52]	28	$A = 2.9 \text{ cm}^2$ $D = -$	35.3 / 0 %	2 years	Avg Post-Op Tegner: 4 Avg Post-Op IKDC: 85.7	
Multiple Gudas Procedures	Gudas et al. [48••]	47	A = OAT: 3.2 cm ²	OAT: 14.64 / 100 % Microfracture: 14.09 /	4.2 years	ICRS Questionairre: OAT at 1 year: 92 % good/excellent	25 OATS (arthroscopic) -graft from medial/lateral trochlea
			A = Microfracture 3.17 cm ² D(both) = -	200 %		Microfracture at 1 year: 86 % good/excellent OAT at 4.2 years: 83 % good/excellent Microfracture at 4.2 years: 63 % good/excellent	22 Microfracture
Pascu	Pascual et al. [56••]	46	A = Overall: 4.5 cm ² A = Allograft: 2.4 cm ² A = ARIF: 2.14 cm ²	34 / 0 %	4 years	Statistically significant improvement on all scales: Noyes, Tegner, Lysholm, IKDC, KOOS, and Short Form-12 (SF-12).	Osteochondral Allograft ARIF (non-absorable) Loose body removal Microfracture ACI
			A = Loose Body Reomval: 2.11 cm ² A = Microfracture: 1 cm ²				Debridement
			$A = ACI: 2.26 \text{ cm}^{2}$ $D (all) = -$				

A area, D depth [2••, 3••, 4, 5, 15, 47, 48••, 49–53, 56••, 68, 70••, 71–73, 76, 77, 82–84]

🙆 Springer

and violation of the articular cartilage surface with subsequent fibrocartilage (inferior mechanical properties, as compared with hyaline cartilage) fill.

The retrograde approach requires image intensification or use of an anterior cruciate ligament guide. While technically more challenging, this approach does not violate the articular cartilage and allows easier access to posterior lesions. Previous authors have described the use of intraoperative MRI guidance with an 80 % relief of symptoms and return to normal physical activity at an average of 3 years followup [61••]. Electromagnetic navigation systems are under investigation [62, 63].

Long-term follow-up has demonstrated the superiority of drilling in skeletally immature patients, as compared with adults. Specifically, they are more likely to experience symptomatic relief [47], with up to 100 % return to activities in juvenile patients [51].

Microfracture Microfracture allows extrusion of marrow elements into the lesion, stimulating fibrocartilage fill. It is most effective in lesions smaller than 2.5 cm² [48••], although current research has not elucidated a maximal depth for which microfracture has its greatest likelihood of success. Hence, small, unstable lesions in low-demand patients can likely be effectively treated with microfracture. First, the lesion is debrided to a stable cartilage rim. Next, the calcified cartilage layer is removed with a curette [64]. The subchondral bone is then perforated with a microfracture awl. These perforations should be as close together as possible without breaking into adjacent holes-approximately 2-3 mm apart. The awl should penetrate deep enough (2-4 mm) that blood and fat droplets extrude from the holes upon removal of the awl. These droplets contain pluripotent stem cells and growth factors from the marrow (Fig. 5). Postoperatively, restricted weight bearing helps to ensure adhesion of the fibrocartilage clot to the defect, while CPM encourages improved tissue formation. While shortterm outcomes are generally excellent, the durability of outcomes has been limited, possibly due to the inferior ability of fibrocartilage to withstand shear stress, as compared with articular cartilage [65].

Gudas [48••] randomized 50 skeletally immature patients to either microfracture or OATS for treatment of femoral condylar OCD. The average lesional size in the microfracture group was 3.17 cm^2 , similar to the 3.2 cm^2 of the OATS group. At 1 year, both groups had good or excellent results in their functional and objective assessment, but at 4.2 years, the OATS group maintained an 83 % good or excellent result, while the microfracture group dropped to 63 %. Failure rates were 41 % in the microfracture group and 0 % in the OATS group, with an inverse relationship between defect size and outcome in the microfracture group (patients with lesions >3 cm² did worse than those with

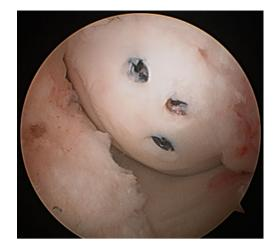

Fig. 4 Arthroscopic view of final product of an arthroscopic reduction and internal fixation using 3 Accutrack screws to secure an osteochondritis dissecans fragment in place

lesions <2 cm²), without a similar relationship in the OATS group. Only 14 % of patients in the microfracture group returned to their preinjury level at 4.2 years versus 81 % in the OATS group. As has been mentioned, this study analyzed 2- to 4-cm² lesions, larger than the recommended size of 2.5 cm². This reinforces the effectiveness of microfracture in treating lesions smaller than 2.5 cm² and highlights its shortcomings in lesions larger than 3 cm [2••].

Restorative

Autologous chondrocyte implantation Current evidence dictates that autologous chondrocyte implantation (ACI) is most effective in OCD lesions larger than 2.5 cm² in low-demand patients. ACI is a two-stage cellularly based autograft technique [66, 67]. The first stage involves an arthroscopic biopsy (150–500 mg) from healthy cartilage in the non-weight-bearing region of the intercondylar

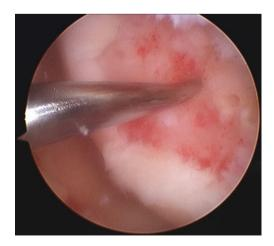

Fig. 5 Arthroscopic view of osteochondritis dissecans lesion undergoing microfracture

notch. Cartilage from a damaged fragment should not be used in the harvest. These cells are grown in vitro over 4–6 weeks, at which point the patient returns for implantation. During this procedure, the calcified cartilage is removed, and the lesion is debrided to stable vertical walls. The defect is covered with a synthetic collagen membrane that is sutured to the healthy edges of the debrided defect. Fibrin glue is then used to seal the edges, and the cultured cells are injected beneath the patch. One edge is left open until the cells are injected. The remaining defect is then securely closed with sutures and glue. The construct is delicate and, as such, is treated similarly to microfracture and OATS, with weight-bearing restrictions for 6 weeks and immediate CPM.

While not necessary in lesions with a depth of less than 8 mm, ACI can be combined with autologous bone grafting for defects that are deeper than 8-10 mm [68]. Bone grafting can be performed at the time of harvest arthroscopy or during cartilage implantation. An additional periosteal or synthetic collagen patch is sutured or glued to the implanted bone graft, and then, as was described above, another patch is sutured and glued over this patch and the cells are injected in between the two patches. This variant is called the sandwich technique. Although the authors prefer the suture technique to secure the patch to the bone graft, current evidence does not suggest a superiority of either the suture or the glue technique. More recent techniques include the use of a synthetic collagen patch to avoid symptomatic graft hypertrophy commonly seen with periosteal patches, requiring reoperation in 25.7 % of cases [69].

Cole et al. [70••], in a review of 40 patients treated with ACI who had previously failed at least one non-ACI procedure for OCD of the knee, reported statistically significant improvements in several outcome scores. Many authors have reviewed ACI plus bone grafting and have found good or excellent results in 73 %-86 % of patients [2.., 15]. Peterson et al. (71) reported on 58 patients who underwent ACI for their knee OCD and found 91 % good or excellent results at 2-10 years. Seven of their patients underwent the sandwich technique, while the other 51 were treated solely with ACI. Vijayan et al. [68]recently evaluated matrixassociated ACI, which is a variant of the sandwich technique where both patches are synthetic collagen and are preloaded with the cartilage cells before implantation. They showed 86 % good or excellent results at 5.2 years in 15 patients, all with a defect depth of at least 8 mm.

Other cellular techniques

Several variations of the ACI technique exist. In "one-step" bone marrow derived cellular transplant, venous blood is obtained from the patient 1 day prior to surgery and converted

into platelet rich fibrin gel. On the day of surgery, bone marrow aspirate is harvested from the posterior iliac crest and processed to obtain a concentrate containing nucleated cells. The concentrate is then loaded onto a hyaluronic acid membrane scaffold. After routine debridement, the scaffold is loaded into the defect followed by the fibrin gel. Two recent studies have evaluated this technique and reported statistically significant improvement in several outcome scores, as well as improvement on MRI [49, 72]. Although these preliminary results for lesions averaging smaller than 5 cm³ are promising, the cost of this procedure may be prohibitive.

Bone cartilage paste grafting has been used to augment the microfracture technique. Articular cartilage and cancellous bone are harvested from the intercondylar notch and morselized into a paste that is then held in place over the defect for 1–2 min. The entire defect is not filled with the paste; rather, the paste is impacted such that it penetrates into the holes made by the awl [1••]. Stone et al. [73]found an 85.6 % success rate at 12 years, with defects averaging 28.6 cm² years, using this technique to treat knee cartilage defects. However, they noticed only a minimal amount of hyaline cartilage formation in the paste when biopsied.

New techniques making use of biomimetic osteochondral scaffolds are currently investigational. In these techniques, microfracture is combined with placement of a threedimensional, composite, trilayered structure that mimics osteochondral anatomy to promote formation of hyaline cartilage. Kon et al. [52]looked at 28 patients with osteochondral defects, 6 of whom had OCD lesions, and at 2 years they showed complete filling of the cartilage and complete integration of the graft in 70 % of the cases. Graft loosening and graft hypertrophy were reported in one case each, and better early clinical results were seen in patients with lesions located on the femoral condyles, as opposed to the patella. The results are applicable to lesions <3 cm². Longer-term results in a larger number of patients are necessary to validate this technique.

Lastly, both the DeNovo natural tissue graft (Zimmer, Warsaw, IN/ISTO, St Louis, MO) and DeNovo engineered tissue graft (Zimmer, Warsaw, IN/ISTO, St Louis, MO) are under investigation. Both grafts are generated from juvenile cartilage cells, which have a greater anabolic capacity than does adult tissue [74] and are easy to implant in a singlestage procedure using a fibrin sealant for fixation. No outcomes have been reported to date.

Reconstructive

Osteochondral autograft transplant (OATS)

OATS is most effective in lesions smaller than 2.5 cm^2 in high-demand patients. This technique transfers both

articular cartilage and subchondral bone from a non-weightbearing area of the knee to the site of the defect. The OCD lesion is first prepared into a round shape with excision of all diseased bone and cartilage. Dowels (termed mosaic*plastv* if more than one plug is used) of healthy cartilage and underlying bone are then harvested from the nonarticulating superior lateral femoral condyle or medial/lateral trochlea, matching the size of the defect. The dowel(s) is (are) press-fit into the defect until flush with the surrounding cartilage. Implantation should be performed with a larger number of less forceful impacts to increase chondrocyte survival [75]. Limitations to this technique include the relative scarcity of donor cartilage, difficulties in restoring normal condylar contour, and donor site morbidity [1..., 48...]. It is for these reasons that larger lesions are preferentially treated with allograft. Smaller lesions and lesions of the medial femoral condyle treated with OATS have better clinical outcomes than those of the lateral condyle or patellofemoral compartment [76]. Achieving surface congruency is technically challenging, especially with the use of multiple grafts, and inevitably results in fibrocartilage fill in the interstices. Hence, the authors prefer to use a single plug, with either autograft for smaller lesions or allograft in larger lesions, whenever possible.

Ollat et al. (76) conducted a multicenter, retrospective study of 142 OATS procedures, 61 performed for OCD. At 8 years, the authors found 72.5 % good or excellent results. Miniaci et al. [77] reported on a variant of the OATS technique for treating OCD in which they drilled though the center of an unstable fragment into subchondral bone and placed a dowel through the artificially created hole to obtain primary fixation of the fragment. They then used subsequent dowels to augment this fixation on the peripheral aspects of the OCD fragment, creating a biologic splint for the unstable fragment. At an average of 3.4 years, all 20 patients were pain free, and 100 % had normal or nearly normal knees, although they did not comment on lesion area/depth.

Osteochondral allografting

Osteochondral allografting is indicated for lesions too large to be accommodated by OATS, as well as lesions that have failed other restorative techniques. Briefly, the OCD lesion in the recipient knee is debrided, and sclerotic bone is removed, such that a cylindrical hole is created and healthy surrounding bone and cartilage remain at the periphery (Fig. 6a, b). One or more cylindrical bone plugs with the overlying articular cartilage are harvested from a fresh, viable, and size- and age-matched cadaveric specimen in the same area as the lesion on the recipient knee to match surface congruity and thickness. The graft is ideally press-fit (Fig. 6c), with augmentation using bioabsorable compression screws or headless variable pitch titanium screws if necessary.

Several studies have used validated outcome scores and patient satisfaction rate to demonstrate the success of osteochondral allografting at 2- to 4-year follow-up [29, 56••, 78]. Krych et al. [79]reported an 88 % return to sport rate at a 2.5-year follow-up in 43 athletes who underwent osteochondral allografting, although only 12 % of the lesions were due to OCD. Garret [80] reported a 94 % success rate at an average of 3 years postoperatively in adult patients treated with press-fit osteochondral allografts for lateral femoral condylar OCD. Therefore, lesions larger than 2.5 cm² in high-demand patients should be treated with allograft.

Fig. 6 a Intraoperative clinical photograph of an osteochondritis dissecans lesion of the medial femoral condyle.
b Intraoperative clinical photograph after lesional preparation. c Intraoperative clinical photograph after placement of an osteochondral allograft restoring continuity of the articular cartilage

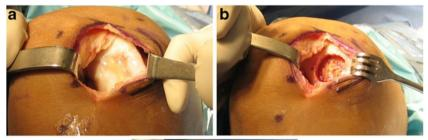

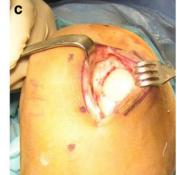

Conclusion

A variety of operative techniques exist to address OCD lesions, and treatment selection depends upon physeal status, fragment stability, and lesional size. Superior outcomes are observed in skeletally immature patients, males, smaller lesions, and a shorter duration of preoperative symptoms. Small, stable juvenile lesions can be considered for a trial of nonoperative treatment. If there is a salvageable fragment, drilling with arthroscopic fixation of the fragment can be attempted. If fragment salvage is not possible, a variety of restorative procedures exist, and procedure selection depends upon the size and depth of the lesion. Adequately powered randomized controlled trials will be necessary to determine which of these procedures best addresses these lesions.

Disclosure No potential conflicts of interest relevant to this article were reported.

References

Papers of particular interest, published recently, have been highlighted as:

•• Of major importance

- Kon E, Vannini F, Buda R, Filardo G, Cavallo M, Ruffilli A, et al. How to treat osteochondritis dissecans of the knee: surgical techniques and new trends: AAOS exhibit selection. J Bone Joint Surg Am Vol. 2012;94(1):e1(-8). Epub 2012/01/06. This recent paper looked at five different surgical techniques for knee OCD and showed encouraging results with each technique, with the best results coming from ACI.
- Ochs BG, Muller-Horvat C, Albrecht D, Schewe B, Weise K, Aicher WK, et al. Remodeling of articular cartilage and subchondral bone after bone grafting and matrix-associated autologous chondrocyte implantation for osteochondritis dissecans of the knee. Am J Sports Med. 2011;39(4):764–73. Epub 2011/01/05. This 2011 study reported 2- to 5-year results of ACI plus bone grafting for treatment of knee OCD and demonstrated a 73 % excellent/good Lysholm score.
- 3. •• Millington KL, Shah JP, Dahm DL, Levy BA, Stuart MJ. Bioabsorbable fixation of unstable osteochondritis dissecans lesions. Am J Sports Med. 2010;38(10):2065–70. Epub 2010/07/ 03. This study examined various bioabsorable fixation devices for adult knee OCD and found a 33 % nonunion rate, almost all of which occurred in patients who did not undergo microfracture or drilling at the time of their fixation. This illustrates the benefit the pluripotent stem cells can have on treating OCD.
- Magnussen RA, Carey JL, Spindler KP. Does operative fixation of an osteochondritis dissecans loose body result in healing and longterm maintenance of knee function? Am J Sports Med. 2009;37 (4):754–9. Epub 2009/02/11.
- Weckstrom M, Parviainen M, Kiuru MJ, Mattila VM, Pihlajamaki HK. Comparison of bioabsorbable pins and nails in the fixation of adult osteochondritis dissecans fragments of the knee: an outcome of 30 knees. Am J Sports Med. 2007;35(9):1467–76. Epub 2007/04/11.

- Wang TW, Knopp WD, Bush-Joseph CA, Bach Jr BR. Osteochondritis dissecans of the knee. Phys Sports Med. 1998;26(8):31–6. Epub 1998/08/01.
- Schenck Jr RC, Goodnight JM. Osteochondritis dissecans. J Bone Joint Surg Am Vol. 1996;78(3):439–56. Epub 1996/03/ 01.
- Kadakia AP, Sarkar J. Osteochondritis dissecans of the talus involving the subtalar joint: a case report. J Foot Ankle Surg Off Publ Am Coll Foot Ankle Surg. 2007;46(6):488–92. Epub 2007/ 11/06.
- Lee YK, Lee M, Lee JM. Osteochondral autograft transplantation for osteochondritis dissecans of the scaphoid: case report. J Hand Surg. 2011;36(5):820–3. Epub 2011/04/30.
- Cahill BR, Phillips MR, Navarro R. The results of conservative management of juvenile osteochondritis dissecans using joint scintigraphy. A prospective study. Am J Sports Med. 1989;17(5):601– 5. discussion 5–6. Epub 1989/09/01.
- Hughston JC, Hergenroeder PT, Courtenay BG. Osteochondritis dissecans of the femoral condyles. J Bone Joint Surg Am Vol. 1984;66(9):1340–8.
- Linden B. The incidence of osteochondritis dissecans in the condyles of the femur. Acta Orthop Scand. 1976;47(6):664–7. Epub 1976/12/01.
- Crawford DC, Safran MR. Osteochondritis dissecans of the knee. J Am Acad Orthop Surg. 2006;14(2):90–100. Epub 2006/02/ 10.
- Hefti F, Beguiristain J, Krauspe R, Moller-Madsen B, Riccio V, Tschauner C, et al. Osteochondritis dissecans: a multicenter study of the European Pediatric Orthopedic Society. J Pediatr Orthop B. 1999;8(4):231–45. Epub 1999/10/08.
- Steinhagen J, Bruns J, Deuretzbacher G, Ruether W, Fuerst M, Niggemeyer O. Treatment of osteochondritis dissecans of the femoral condyle with autologous bone grafts and matrixsupported autologous chondrocytes. Int Orthop. 2010;34(6):819– 25. Epub 2009/07/25.
- 16. •• Heywood CS, Benke MT, Brindle K, Fine KM. Correlation of magnetic resonance imaging to arthroscopic findings of stability in juvenile osteochondritis dissecans. Arthrosc J Arthrosc Relat Surg Off Publ Arthrosc Assoc N Am Int Arthrosc Assoc. 2011;27 (2):194–9. Epub 2010/10/26. These authors used the De Smet criteria to determine the stability of knee OCD fragments with MRI, using arthroscopy as the gold standard. They found up to 100 % sensitivity but only 50 % specificity using this criteria.
- Bradley J, Dandy DJ. Osteochondritis dissecans and other lesions of the femoral condyles. J Bone Joint Surg Br Vol. 1989;71 (3):518–22. Epub 1989/05/01.
- Aichroth PM, Patel DV, Marx CL. Congenital discoid lateral meniscus in children. A follow-up study and evolution of management. J Bone Joint Surg Br Vol. 1991;73(6):932–6. Epub 1991/11/ 01.
- Kamei G, Adachi N, Deie M, Nakamae A, Nakasa T, Shibuya H, et al. Characteristic shape of the lateral femoral condyle in patients with osteochondritis dissecans accompanied by a discoid lateral meniscus. J Orthop Sci Off J Jpn Orthop Assoc. 2012;17(2):124–8. Epub 2012/01/10.
- Chambers HG, Shea KG, Carey JL. AAOS Clinical Practice Guideline: diagnosis and treatment of osteochondritis dissecans. J Am Acad Orthop Surg. 2011;19(5):307–9. Epub 2011/ 05/04.
- Kocher MS, Tucker R, Ganley TJ, Flynn JM. Management of osteochondritis dissecans of the knee: current concepts review. Am J Sports Med. 2006;34(7):1181–91. Epub 2006/ 06/24.
- Cahill BR. Osteochondritis dissecans of the knee: treatment of juvenile and adult forms. J Am Acad Orthop Surg. 1995;3 (4):237–47. Epub 1995/07/01.

- Brand RA. 50 Years ago in CORR: The so-called osteochondritis dissecans of Konig Shigeo Nagura, MD CORR 1961;18:100–122. Clinical orthopaedics and related research. 2011;469(10):2975–6. Epub 2011/07/20.
- Makino A, Muscolo DL, Puigdevall M, Costa-Paz M, Ayerza M. Arthroscopic fixation of osteochondritis dissecans of the knee: clinical, magnetic resonance imaging, and arthroscopic followup. Am J Sports Med. 2005;33(10):1499–504. Epub 2005/07/13.
- Williams Jr JS, Bush-Joseph CA, Bach Jr BR. Osteochondritis dissecans of the knee. Am J Knee Surg. 1998;11(4):221–32. Epub 1998/12/16.
- Pill SG, Ganley TJ, Milam RA, Lou JE, Meyer JS, Flynn JM. Role of magnetic resonance imaging and clinical criteria in predicting successful nonoperative treatment of osteochondritis dissecans in children. J Pediatr Orthop. 2003;23(1):102–8. Epub 2002/12/25.
- de Gauzy Sales J, Mansat C, Darodes PH, Cahuzac JP. Natural course of osteochondritis dissecans in children. J Pediatr Orthop B. 1999;8(1):26–8. Epub 2000/03/10.
- Chambers HG, Shea KG, Anderson AF, Brunelle TJ, Carey JL, Ganley TJ, et al. Diagnosis and treatment of osteochondritis dissecans. J Am Acad Orthop Surg. 2011;19(5):297–306. Epub 2011/ 05/04.
- McCulloch PC, Kang RW, Sobhy MH, Hayden JK, Cole BJ. Prospective evaluation of prolonged fresh osteochondral allograft transplantation of the femoral condyle: minimum 2-year followup. Am J Sports Med. 2007;35(3):411–20. Epub 2007/01/31.
- Detterline AJ, Goldstein JL, Rue JP, Bach Jr BR. Evaluation and treatment of osteochondritis dissecans lesions of the knee. J Knee Surg. 2008;21(2):106–15. Epub 2008/05/27.
- Wilson JN. A diagnostic sign in osteochondritis DISSECANS OF THE KNEE. J Bone Joint Surg Am Vol. 1967;49(3):477–80. Epub 1967/04/01.
- Conrad JM, Stanitski CL. Osteochondritis dissecans: Wilson's sign revisited. Am J Sports Med. 2003;31(5):777–8. Epub 2003/09/17.
- Caffey J, Madell SH, Royer C, Morales P. Ossification of the distal femoral epiphysis. J Bone Joint Surg Am Vol. 1958;40-A(3):647– 54. passim. Epub 1958/06/01.
- 34. Ribbing S. The hereditary multiple epiphyseal disturbance and its consequences for the aetiogenesis of local malacias–particularly the osteochondrosis dissecans. Acta Orthop Scand. 1955;24 (4):286–99. Epub 1955/01/01.
- Scheller S. Roentgenographic studies on epiphysial growth and ossification in the knee. Acta Radiol Suppl. 1960;195:1–303. Epub 1960/01/01.
- Dipaola JD, Nelson DW, Colville MR. Characterizing osteochondral lesions by magnetic resonance imaging. Arthrosc J Arthrosc Relat Surg Off Publ Arthrosc Assoc N Am Int Arthrosc Assoc. 1991;7(1):101–4. Epub 1991/01/01.
- Nelson DW, DiPaola J, Colville M, Schmidgall J. Osteochondritis dissecans of the talus and knee: prospective comparison of MR and arthroscopic classifications. J Comput Assist Tomogr. 1990;14 (5):804–8. Epub 1990/09/01.
- Quatman CE, Quatman-Yates CC, Schmitt LC, Paterno MV. The clinical utility and diagnostic performance of MRI for identification and classification of knee osteochondritis dissecans. J Bone Joint Surg Am Vol. 2012;94(11):1036–44. Epub 2012/05/29.
- De Smet AA, Ilahi OA, Graf BK. Reassessment of the MR criteria for stability of osteochondritis dissecans in the knee and ankle. Skelet Radiol. 1996;25(2):159–63. Epub 1996/02/01.
- Kijowski R, Blankenbaker DG, Shinki K, Fine JP, Graf BK, De Smet AA. Juvenile versus adult osteochondritis dissecans of the knee: appropriate MR imaging criteria for instability. Radiology. 2008;248(2):571–8. Epub 2008/06/17.
- Samora WP, Chevillet J, Adler B, Young GS, Klingele KE. Juvenile osteochondritis dissecans of the knee: predictors of lesion stability. J Pediatr Orthop. 2012;32(1):1–4. Epub 2011/12/17.

- Guhl JF. Arthroscopic treatment of osteochondritis dissecans. Clin Orthop Relat Res. 1982;167:65–74. Epub 1982/07/01.
- 43. De Smet AA, Fisher DR, Graf BK, Lange RH. Osteochondritis dissecans of the knee: value of MR imaging in determining lesion stability and the presence of articular cartilage defects. AJR Am J Roentgenol. 1990;155(3):549–53. Epub 1990/09/01.
- 44. O'Connor MA, Palaniappan M, Khan N, Bruce CE. Osteochondritis dissecans of the knee in children. A comparison of MRI and arthroscopic findings. J Bone Joint Surg Br Vol. 2002;84(2):258–62. Epub 2002/04/02.
- Kramer J, Stiglbauer R, Engel A, Prayer L, Imhof H. MR contrast arthrography (MRA) in osteochondrosis dissecans. J Comput Assist Tomogr. 1992;16(2):254–60. Epub 1992/03/01.
- Haims AH, Katz LD, Ruwe PA. MR Arthrography of the Knee. Semin Musculoskelet Radiol. 1998;2(4):385–96. Epub 2001/06/02.
- Louisia S, Beaufils P, Katabi M, Robert H. Transchondral drilling for osteochondritis dissecans of the medial condyle of the knee. Knee Surg Sports Traumatol Arthrosc Off J ESSKA. 2003;11 (1):33–9. Epub 2003/01/28.
- 48. •• Gudas R, Simonaityte R, Cekanauskas E, Tamosiunas R. A prospective, randomized clinical study of osteochondral autologous transplantation versus microfracture for the treatment of osteochondritis dissecans in the knee joint in children. J Pediatr Orthop. 2009;29(7):741–8. Epub 2010/01/28. This randomized control trial compared OATS and microfracture for treatment of juvenile OCD and demonstrated a superior performance of the OATS group, as compared with the microfracture group, especially at longer term follow-up.
- Vannini F, Battaglia M, Buda R, Cavallo M, Giannini S. "One step" treatment of juvenile osteochondritis dissecans in the knee: clinical results and T2 mapping characterization. Orthop Clin N Am. 2012;43(2):237–44. vi. Epub 2012/04/07.
- Wright RW, McLean M, Matava MJ, Shively RA. Osteochondritis dissecans of the knee: long-term results of excision of the fragment. Clin Orthop Relat Res. 2004;424:239–43. Epub 2004/07/09.
- 51. Yonetani Y, Tanaka Y, Shiozaki Y, Kanamoto T, Kusano M, Tsujii A, et al. Transarticular drilling for stable juvenile osteochondritis dissecans of the medial femoral condyle. Knee Surg Sports Traumatol Arthrosc. 2011. Epub 2011/11/11.
- Kon E, Delcogliano M, Filardo G, Busacca M, Di Martino A, Marcacci M. Novel nano-composite multilayered biomaterial for osteochondral regeneration: a pilot clinical trial. Am J Sports Med. 2011;39(6):1180–90. Epub 2011/02/12.
- 53. Lim HC, Bae JH, Park YE, Park YH, Park JH, Park JW, et al. Long-term results of arthroscopic excision of unstable osteochondral lesions of the lateral femoral condyle. J Bone Joint Surg Br Vol. 2012;94(2):185–9. Epub 2012/02/11.
- 54. Chambers HG, Shea KG, Anderson AF, Jojo Brunelle TJ, Carey JL, Ganley TJ, et al. American academy of orthopaedic surgeons clinical practice guideline on: the diagnosis and treatment of osteochondritis dissecans. J Bone Joint Surg Am Vol. 2012;94 (14):1322–4. Epub 2012/07/20.
- Linden B. Osteochondritis dissecans of the femoral condyles: a long-term follow-up study. J Bone Joint Surg Am Vol. 1977;59 (6):769–76. Epub 1977/09/01.
- 56. •• Pascual-Garrido C, Friel NA, Kirk SS, McNickle AG, Bach Jr BR, Bush-Joseph CA, et al. Midterm results of surgical treatment for adult osteochondritis dissecans of the knee. Am J Sports Med. 2009;37 Suppl 1:125S–30S. Epub 2009/10/29. These authors studied various surgical techniques for treatment of knee OCD and found improvement in knee function scores across the board, with the most improvement coming in patients treated with ARIF and, surprisingly, loose-body removal.
- Anderson AF, Pagnani MJ. Osteochondritis dissecans of the femoral condyles. Long-term results of excision of the fragment. Am J Sports Med. 1997;25(6):830–4. Epub 1997/12/16.

- Nakagawa T, Kurosawa H, Ikeda H, Nozawa M, Kawakami A. Internal fixation for osteochondritis dissecans of the knee. Knee Surg Sports Traumatol Arthrosc Off J ESSKA. 2005;13(4):317– 22. Epub 2004/05/28.
- Alford JW, Cole BJ. Cartilage restoration, part 2: techniques, outcomes, and future directions. Am J Sports Med. 2005;33(3):443–60. Epub 2005/02/18.
- Pascual-Garrido C, Tanoira I, Muscolo DL, Ayerza MA, Makino A. Viability of loose body fragments in osteochondritis dissecans of the knee. A series of cases. Int Orthop. 2010;34(6):827–31. Epub 2010/02/16.
- 61. •• Ojala R, Kerimaa P, Lakovaara M, Hyvonen P, Lehenkari P, Tervonen O, et al. MRI-guided percutaneous retrograde drilling of osteochondritis dissecans of the knee. Skelet Radiol. 2011;40 (6):765–70. Epub 2011/02/18. This paper described a relatively new technique using open MRI as the imaging modality to guide drill placement when performing retrograde drilling of OCD lesions. They showed MRI guidance to be accurate and effective.
- 62. Hoffmann M, Petersen JP, Schroder M, Hartel M, Kammal M, Rueger JM, et al. Accuracy analysis of a novel electromagnetic navigation procedure versus a standard fluoroscopic method for retrograde drilling of osteochondritis dissecans lesions of the knee. Am J Sports Med. 2012;40(4):920–6. Epub 2012/02/04.
- 63. Hoffmann M, Schroder M, Petersen JP, Spiro AS, Kammal M, Lehmann W, et al. Arthroscopically assisted retrograde drilling for osteochondritis dissecans (OCD) lesions of the knee. Knee Surg Sports Traumatol Arthrosc Off J ESSKA. 2012. Epub 2012/01/20.
- 64. Frisbie DD, Trotter GW, Powers BE, Rodkey WG, Steadman JR, Howard RD, et al. Arthroscopic subchondral bone plate microfracture technique augments healing of large chondral defects in the radial carpal bone and medial femoral condyle of horses. Vet Surg. 1999;28(4):242–55. Epub 1999/07/29.
- 65. Shah MR, Kaplan KM, Meislin RJ, 3rd Bosco JA. Articular cartilage restoration of the knee. Bull NYU Hosp Joint Dis. 2007;65(1):51–60. Epub 2007/06/02.
- 66. Freeman DE. Standing surgery of the neck and thorax. Vet Clin N Am Equine Pract. 1991;7(3):603–26. Epub 1991/12/01.
- Peterson L, Brittberg M, Kiviranta I, Akerlund EL, Lindahl A. Autologous chondrocyte transplantation. Biomechanics and longterm durability. Am J Sports Med. 2002;30(1):2–12. Epub 2002/ 01/19.
- 68. Vijayan S, Bartlett W, Bentley G, Carrington RW, Skinner JA, Pollock RC, et al. Autologous chondrocyte implantation for osteochondral lesions in the knee using a bilayer collagen membrane and bone graft: a two- to eight-year follow-up study. J Bone Joint Surg Br Vol. 2012;94(4):488–92. Epub 2012/03/22.
- 69. Gomoll AH, Probst C, Farr J, Cole BJ, Minas T. Use of a type I/III bilayer collagen membrane decreases reoperation rates for symptomatic hypertrophy after autologous chondrocyte implantation. Am J Sports Med. 2009;37 Suppl 1:20S–3S. Epub 2009/10/21.
- 70. •• Cole BJ, Deberardino T, Brewster R, Farr J, Levine DW, Nissen C, et al. Outcomes of Autologous Chondrocyte Implantation in Study of the Treatment of Articular Repair (STAR) Patients With Osteochondritis Dissecans. Am J Sports Med. 2012. Epub 2012/07/24. The most recent study cited, this paper demonstrated an 85 % success rate of ACI in treating OCD knees that had previously failed one or more non-ACI treatments.

- Peterson L, Minas T, Brittberg M, Lindahl A. Treatment of osteochondritis dissecans of the knee with autologous chondrocyte transplantation: results at two to ten years. J Bone Joint Surg Am Vol. 2003;85-A Suppl 2:17–24. Epub 2003/05/02.
- Buda R, Vannini F, Cavallo M, Grigolo B, Cenacchi A, Giannini S. Osteochondral lesions of the knee: a new one-step repair technique with bone-marrow-derived cells. J Bone Joint Surg Am Vol. 2010;92 Suppl 2:2–11. Epub 2010/12/09.
- 73. Stone KR, Walgenbach AW, Freyer A, Turek TJ, Speer DP. Articular cartilage paste grafting to full-thickness articular cartilage knee joint lesions: a 2- to 12-year follow-up. Arthrosc J Arthrosc Relat Surg Off Publ Arthrosc Assoc N Am Int Arthrosc Assoc. 2006;22(3):291–9. Epub 2006/03/07.
- McNickle AG, Provencher MT, Cole BJ. Overview of existing cartilage repair technology. Sports Med Arthrosc Rev. 2008;16 (4):196–201. Epub 2008/11/18.
- Kang RW, Friel NA, Williams JM, Cole BJ, Wimmer MA. Effect of impaction sequence on osteochondral graft damage: the role of repeated and varying loads. Am J Sports Med. 2010;38(1):105–13. Epub 2009/11/17.
- Ollat D, Lebel B, Thaunat M, Jones D, Mainard L, Dubrana F, et al. Mosaic osteochondral transplantations in the knee joint, midterm results of the SFA multicenter study. Orthop Traumatol Surg Res OTSR. 2011;97(8 Suppl):S160–6. Epub 2011/11/01.
- 77. Miniaci A, Tytherleigh-Strong G. Fixation of unstable osteochondritis dissecans lesions of the knee using arthroscopic autogenous osteochondral grafting (mosaicplasty). Arthrosc J Arthrosc Relat Surg Off Publ Arthrosc Assoc N Am Int Arthrosc Assoc. 2007;23 (8):845–51. Epub 2007/08/08.
- Emmerson BC, Gortz S, Jamali AA, Chung C, Amiel D, Bugbee WD. Fresh osteochondral allografting in the treatment of osteochondritis dissecans of the femoral condyle. Am J Sports Med. 2007;35(6):907–14. Epub 2007/03/21.
- Krych AJ, Robertson CM, 3rd Williams RJ. Return to athletic activity after osteochondral allograft transplantation in the knee. Am J Sports Med. 2012;40(5):1053–9. Epub 2012/02/10.
- Garrett JC. Fresh osteochondral allografts for treatment of articular defects in osteochondritis dissecans of the lateral femoral condyle in adults. Clin Orthop Relat Res. 1994;303:33–7. Epub 1994/06/01.
- De Smet AA, Ilahi OA, Graf BK. Untreated osteochondritis dissecans of the femoral condyles: prediction of patient outcome using radiographic and MR findings. Skeletal Radiol. 1997;26 (8):463–7. Epub 1997/08/01.
- Navarro R, Cohen M, Filho MC, da Silva RT. The arthroscopic treatment of osteochondritis dissecans of the knee with autologous bone sticks. Arthrosc J Arthrosc Relat Surg Off Publ Arthrosc Assoc N Am Int Arthrosc Assoc. 2002;18(8):840–4. Epub 2002/ 10/09.
- Lintz F, Pujol N, Pandeirada C, Boisrenoult P, Beaufils P. Hybrid fixation: evaluation of a novel technique in adult osteochondritis dissecans of the knee. Knee Surg Sports Traumatol Arthrosc Off J ESSKA. 2011;19(4):568–71. Epub 2010/09/21.
- 84. Kocher MS, Micheli LJ, Yaniv M, Zurakowski D, Ames A, Adrignolo AA. Functional and radiographic outcome of juvenile osteochondritis dissecans of the knee treated with transarticular arthroscopic drilling. Am J Sports Med. 2001;29(5):562–6. Epub 2001/09/28.