

The Role of Orthobiologics in the Management of Tendon and Fascia Injuries in Sports

45

Ron Gilat, Ferran Abat, Jorge Chahla, Eric D. Haunschild, Lior Laver, and Brian Cole

45.1 Introduction

Orthobiologics have emerged as a promising treatment modality, seeking to enhance musculoskeletal regeneration and repair. This overarching term comprises many developing treatments, including isolated growth factors, platelet-rich plasma (PRP), cell-based therapies, and scaffolds. Preclinical studies and initial enthusiasm have resulted in substantial research efforts. Preliminary results of these efforts suggest improved function, decreased pain, and early return to play in several different soft tissue injuries; however, true reproducible soft tissue regeneration has not been demonstrated [1, 2].

Department of Orthopaedic Surgery, Shamir Medical Center and Tel Aviv University, Tel Aviv, Israel

F. Abat

Sports Orthopaedic Department, Re-sport Clinic, Barcelona, Spain

Blanquerna University Ramon Llull, Barcelona, Spain

J. Chahla · E. D. Haunschild · B. Cole Midwest Orthopaedics at Rush University Medical Center, Chicago, IL, USA

L. Laver

Department of Orthopaedics, Sports Medicine Unit, HYMC, A Technion University Hospital, Hadera, Israel

ArthroSport Sports Medicine, ArthroSport Clinic, Tel-Aviv, Israel

© ESSKA 2020 L. Laver et al. (eds.), *Basketball Sports Medicine and Science*, https://doi.org/10.1007/978-3-662-61070-1_45

As in all athletes, tendon and fascia injuries are very prevalent in basketball players. Common tendon and fascia injuries in athletes will be addressed in this chapter including patellar tendinopathy, Achilles tendinopathy, Achilles tendon rupture, plantar fasciitis, and rotator cuff pathology. The optimal treatment for soft tissue injuries is under debate, but most can be managed with conservative measures, including rest, icing, physical therapy, and analgesics for symptomatic relief. While these treatments are often effective, there is increasing interest in the role of orthobiologics in promoting healing, reducing pain, and enabling early return to play [3]. This chapter will relay the most current evidence regarding the efficacy of different orthobiologics for the treatment of tendon injuries in athletes [1].

45.2 Orthobiologics

45.2.1 Corticosteroids

Corticosteroids have long been used as antiinflammatory agents in the treatment of soft tissue injuries in athletes. Corticosteroids can be given intravenously or orally for a systemic effect or injected (intra-muscular, intra-articular, intrabursal, intra-tendinous, or peritendinous) for a more local effect. Either way, corticosteroids are well known for their ability to induce symptomatic relief.

R. Gilat (🖂)

Midwest Orthopaedics at Rush University Medical Center, Chicago, IL, USA

Corticosteroids decrease leukotrienes, prostaglandins, thromboxane A2, and prostacyclin, as well as by stabilize lysosomal membranes of inflammatory cells, decreasing vascular permeability, altering neutrophil chemotaxis and function. They also possess the ability to cross cell membranes and influence RNA transcription and subsequent protein production [4, 5].

Several clinical studies have reported improved outcomes with corticosteroids injections for soft tissue injuries in athletes. Levine et al. have reported improved return to play following corticosteroids and anesthetic injection for severe hamstring injuries in 58 National Football League (NFL) players. They have also reported no complications related to the injection [6]. Stahl et al. performed a prospective, randomized, double-blinded study to assess the effect of methylprednisolone on medial epicondylitis. They have reported short-term improvement in symptoms at 6 weeks followup in the experimental group; however, later follow-ups did not differ with regard to pain [7]. For the treatment of Achilles tendinopathy, corticosteroids have shown no benefit when compared to nonsteroidal anti-inflammatory drugs (NSAIDs) [8].

The use of corticosteroids should be carefully considered due to its significant side effects. There are several potential reported systemic side effects of corticosteroids including, but not limited to, diabetes, weight gain, hypertension, and psychosis when used systemically. Local injections in high concentrations may also confer systemic side effects, as well as local side effects [5]. Nichols performed a meta-analysis reporting on the complications associated with the use of corticosteroids in the treatment of athletic injuries. He reported local side effects including tendon weakening and rupture, postinjection pain flares, subcutaneous fat atrophy, and skin hypopigmentation. As for specific rates for tendon ruptures, he reported plantar fascia rupture to be the most common (53.7%), quadriceps/patellar tendon rupture rates were 9.5%, Achilles tendon rupture rates were 8.4%, and biceps tendon rupture rates were as high as 8.4% as well [9].

Fact Box

The use of corticosteroids should be carefully considered, mainly due to its significant side effects, which includes significant rates of tendon rupture, muscle weakness, and atrophy. However, in select cases their use is applicable and has shown favorable results.

45.2.2 Platelet-Rich Plasma (PRP)

The use of PRP for the management of soft tissue injuries has become increasingly common over the last decade [10, 11]. This is probably due to its potential benefits including its safety, efficient delivery of growth factors, and proteins that might modify acute and chronic pathology, and the potential for expedited recovery from soft tissue injuries used in isolation or as adjunctive treatment [11].

PRP is created by the process of centrifugation of a patient's own blood to produce smallvolume plasma with high platelet concentration. Platelets contain an abundance of growth factors (transforming growth factor [TGF]-b1, plateletderived growth factor, basic fibroblast growth factor, vascular endothelial growth factor, epidermal growth factor, insulin-like growth factor [IGF]-1), which may modify the inflammatory response and impact cell differentiation and proliferation [12–14]. Previous literature has defined PRP as any plasma volume with a platelet concentration above baseline [15]. However, recent literature supports defining PRP as a volume of plasma that has a platelet count of over one million platelets per milliliter (mL) [16, 17]. PRP with a platelet concentration above this proposed cutoff is thought to have a clinically significant impact on tissue healing [17, 18]. However, other authors reported that increased platelet concentration beyond the physiologic level did not improve functional graft healing in an anterior cruciate ligament (ACL) [19] and medial collateral ligament (MCL) animal models [20]. More recent studies are aiming to define optimal concentrations to be used to induce healing according to the specific injured tissue [21–23].

Preparation protocols vary between the many available commercial PRP systems. Generally, blood is drawn from the patient and is mixed with an anticoagulant. Subsequently, a 1- or 2-step centrifugation separates the red blood cells, platelet-poor plasma, and the "buffy-coat". The buffy-coat which contains the highly concentrated platelets and leukocytes and the plasma is then isolated for a second centrifugation (when a manual system is utilized). Prior to the injection, some commercial systems recommend "activation" of the platelets using thrombin or calcium chloride, in order to induce platelet degranulation and release of growth and differentiation factors [24]. A recent analysis of the reporting of PRP processing for musculoskeletal conditions (105 studies) showed that only 11.5% of studies reported on all necessary variables of PRP processing required to repeat the protocol [25]. Moreover, there was no consensus in the machines to be used to prepare the PRP (manual or automatic), number of spins, speed, and time of centrifugation. Automated commercial systems and manual processing methods are used to minimally manipulate desired blood fractions to concentrate LR-PRP and LP-PRP but have been found to produce product variations in blood cell and growth factor concentrations [26-30]. In this regard, both systems can produce similar results when performed correctly [31].

PRP can further be stratified to leukocyte (neutrophil)-rich PRP (LR-PRP) and leukocytepoor PRP (LP-PRP) according to the white blood cell concentration. It has been suggested that LR-PRP can produce pro-inflammatory effects by induction of interleukin-1 β (IL-1 β), tumor necrosis factor (TNF)- α , and metalloproteinases, which may adversely affect tissue healing [32–35]. Recent two case series by Hanisch et al. have found no significant difference in effect between LR-PRP and LP-PRP for Achilles tendinopathy [36]. Many variables contribute to the preparation of what is broadly named PRP, thus the discovery of the optimal preparation method for each unique type of patient, tissue, and injury remains elusive.

Fact Box

The World Anti-Doping Agency (WADA) does not prohibit PRP use generally; however, use of independent growth factors (such as PDGF, VEGF, IGF-1, and FGF) is prohibited. Stem-cell-based therapies may or may not be prohibited, depending on how the cellular material is manipulated or modified for use [37].

45.2.3 Cell-Based Therapies

The rationale for use of mesenchymal stem cells (MSC) is the potential to improve symptoms and possibly augment healing of tissues that have relatively poor intrinsic healing ability such as cartilage, muscle, tendon, ligament, meniscus, and soft tissue to bone interfaces. Although preclinical studies suggest promising potential for MSC to enhance tissue healing, there is limited clinical data to support the use of MSC for the management of musculoskeletal pathologies. These mostly unsubstantiated therapies are being aggressively marketed directly to athletes, with unproven claims regarding their efficacy on outcomes and early return to play.

45.2.3.1 Bone Marrow Aspirate Concentrate (BMAC)

As one of the few techniques approved by the United States Food and Drug Administration (FDA) for the delivery of stem cells, bone marrow aspirate concentration (BMAC) has gained popularity in recent years [38]. Aside from progenitor cells, BMAC is reported to contain an abundance of growth factors and cytokines [33, 39, 40]. All together the contents of BMAC are thought to promote neogenesis, tissue regeneration, immunomodulatory, and anti-inflammatory effects [38, 41].

Bone marrow aspirate is usually performed by percutaneous aspiration of trabecular bone of the iliac crest due to the ease of procurement, relatively low donor site morbidity and a high concentration of progenitor cells [42] (Fig. 45.1). Using a small syringe and multiple aspirations at

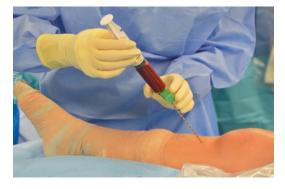

Fig. 45.1 Bone marrow aspiration from proximal tibia



Fig. 45.2 Bone marrow aspiration centrifugation

different locations have been reported to increase progenitor cells concentration [43]. The bone marrow aspirate is then centrifuged in order to separate the mesenchymal stem cells (MSC) [44, 45] (Fig. 45.2). MSC concentration following centrifugation is still relatively low and is estimated to be around 0.001–0.01% [45]. Moreover, the true number of viable MSC that are actually delivered into the lesion is unknown, regardless of the tissue used to procure the cells. To increase the number of MSC, the cells are to be transferred to a lab and undergo cell isolation and culture expansion. However, such laboratory processing of cell preparations is prohibited in the United States, by the Food and Drug Administration (FDA).

Many preclinical and clinical studies have supported the use of BMAC, mainly for the treatment of cartilaginous and articular pathologies (e.g., meniscal injuries) [46–51]; however, there is a paucity of studies supporting the use of BMAC for the treatment of soft tissue injuries.

45.2.3.2 Other Cell-Based Therapies

MSC were first discovered in bone marrow; however, later studies revealed their presence in fetal tissue (umbilical cord and placenta), as well as in adult tissue (adipose tissue, periosteum, blood vessels, synovium, endometrium, dermis, and more) [52–54].

Commonly used MSC sources are autologous adipose tissue and allogenic amniotic tissue. Amniotic tissue contains higher concentrations of MSC when compared to the aforementioned BMAC, with concentrates of 0.9–1.5% [55]. Advantages for the use of amniotic stem cells are high plasticity and pluripotency of the cells, low immunogenicity, high capability to differentiate to major cell lineages, and the lack of donor site morbidity [55]. Adipose tissue is also a common source of MSC due to the abundance of MSC in adipose tissue and the relative ease of access and harvesting of adipose tissue. Adipose MSC are autologous and therefore also raise less ethical concerns [56].

Preclinical studies have supported the use of MSC for various applications. Most preclinical studies have concentrated on the effect of MSC in the treatment of articular cartilage pathology and bone healing [57–63]. Although the use of MSC for the treatment of soft tissue pathology has not been studied extensively, several preclinical studies have assessed the efficacy of MSC in rotator cuff pathology, with conflicting results. Gullota et al. and Yokoya et al. have reported that MSC promote healing of the rotator cuff in rat and rabbit models, respectively [64, 65]. Other studies by Gullota et al. and Chen et al. have raised doubts regarding the ability of MSC to improve rotator cuff healing when used in isolation [66-68]. A recent study by Ma et al. has shown potential benefit of human placenta-derived cells in patellar tendon injury in rats [69]. Many more clinical studies are in progress however to date, there is no high-quality evidence to support the use of MSC in the treatment of soft tissue injuries [70, 71].

Due to the exponential growth in cell-based treatments worldwide without standardization

and transparency, an international expert consensus proposed the DOSES tool for describing cell therapies, which was aimed to allow for better assessment and comparison of different treatments and techniques in the future [70]. This is of critical importance as lack of standardization and rigorous protocols may expose the athlete to serious adverse side effects and complications, including severe infections.

Cell-based therapies have an immense potential to improve management of soft tissue injuries in the athlete. However, more research is required to optimize the treatment protocol for each type of injury in regard to preparation techniques, dosing, delivery, and rehabilitation. Future research efforts should define the best indications and applications for biologic therapies in a way that maximizes both the benefit and the safety of the athlete.

45.3 Soft Tissue Injuries: Tendons and Fascia

The use of orthobiologics for tendon and fascia pathologies is less frequently studied compared to bone and cartilage pathologies [72]. Determining the optimal protocol for the treatment of tendon pathology should begin with differentiating acute tears from chronic degenerative and overuse tendinopathy or tendinosis. While in acute tears the goal may be to increase cellular proliferation and promote/enhance healing, in chronic tendinopathy the goal may more likely be to target the inhibition of matrix-degrading proteases and inflammatory mediators and possibly "jump-start" a healing response. Other considerations include the specific tendon involved, the location within the tendon (myotendinous junction, intra-tendon, or avulsion injuries), timing, and dosing [73].

45.3.1 Patellar and Quadriceps Tendinopathy

Tendinopathies of the extensor mechanism of the knee are common in both professional and ama-

teur basketball players due to the repetitive jumping and loading subjected to the patellar and quadriceps tendons. The most common tendinopathy location of the extensor mechanism is the patellar tendon origin/proximal insertion (65-70% of the cases), followed by the quadriceps tendon insertion at the superior pole of the patella (20-25%), and the patellar tendon insertion on the tibial tuberosity (5-10%) [74]. Both patellar and quadriceps tendinopathies have been historically called "Jumper's knee" due to the high prevalence seen in athletes involved in jumping sports. Several classifications exist with regard to the severity of "jumper's knee" and are based on pain and sports performance [75, 76] and pain intensity [77] (Table 45.1). It has been reported that this injury is prevalent in up to 30% of basketball players. Lian et al. described an overall prevalence of "jumper's knee" of 14.2% in athletes in their report of 613 athletes with the highest prevalence reported in sports associated with high-impact ballistic/explosive loading of the knee extensor mechanism such as volleyball (44.6%) and basketball (31.9%) [78]. Zwerver et al. described a "jumper's knee" prevalence of 11.8% in non-elite basketball players in their report of 891 athletes [79].

Several clinical studies have supported the use of PRP injections for the management of patellar tendinopathy (Fig. 45.3). Dragoo et al. performed a randomized controlled trial comparing LR-PRP to dry needling for the management of patellar tendinopathy in 23 patients. At 12 weeks followup, the LR-PRP group improved significantly more than the dry needling group in regard to the Victorian Institute of Sports Assessment (VISA) score for patellar tendon (25.4 vs. 5.2 points, respectively, p = 0.02). At 26 weeks follow-up, both groups demonstrated a significant improvement, but there was no significant difference between the cohorts (p = 0.66). Of note, three patients crossed over from the dry needling group to the LR-PRP group and were excluded from the final >26 weeks analysis. Additionally, there was a between-group statistically significant age difference (p = 0.04); while patients in the dry needling group had a mean age of 40, patients in the LR-PRP had a mean age of 28 [80]. Vetrano et al.

Stage/			
grade	Blazina classification [75]	Ferretti classification [77]	Roels classification [76]
0		No pain	
Ι	Pain only following activity without functional impairment	Pain only following intense sports activity with no functional impairment	Pain at the infrapatellar or suprapatellar region following training or event
II	Pain during and following activity with satisfactory performance levels	Moderate pain during sports activity with no sports performance restriction	Pain at the beginning of activity, disappearing after warm-up and reappearing after activity completion
III	More prolonged pain during and following activity with progressively increasing difficulty in performing at a satisfactory level	Pain with slight sports performance restriction	Pain during and after activity. The patient is unable to participate in sports
IV		Pain with severe sports performance restriction	Complete rupture of the tendon
V		Pain during daily activity and inability to participate in sport at any level	

Table 45.1 The different existing classifications for "Jumper's knee"

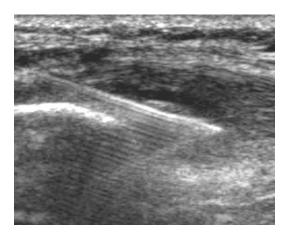

Fig. 45.3 Ultrasound-guided PRP injection for the management of patellar tendinopathy

performed a randomized controlled trial, enrolling 46 consecutive athletes with jumper's knee, and comparing between two ultrasound-guided injections of PRP (performed within 2 weeks) and three sessions of extracorporeal shock wave therapy (ESWT). Both groups significantly improved in symptoms at all follow-up assessments. At 2-months there were no significant differences between the groups in the VISA-patella, VAS, or Blazina scale scores, but, in 6- and 12-month follow-up, the PRP group showed a significantly greater improvement in all scores (P < 0.05 for all) [81]. Along with these randomized controlled studies, several other studies with a lower evidence level have also supported the use of PRP for the treatment of patellar tendinopathy [82–89].

However not all studies have found PRP to be beneficial in patellar tendinopathy; a recent level-I study by Scott et al. compared LR-PRP, LP-PRP, and normal saline injection in athletes with patellar tendinopathy for >6 months. They reported no significant differences in VISA-P, pain, or global rating of change among the three treatment groups at all time points [24]. Notably, this study did not indicate that PRP is ineffective, but rather it was no more effective than saline which in and of itself may have some therapeutic benefits.

Several preclinical and clinical studies involving the management of patellar tendinopathy using cell-based therapies. Ni et al. studied the use of tendon-derived stem cells (TDSC) in rat patellar tendon window defect model. They reported significantly higher ultimate stress and young's modulus of elasticity in the TDSC group and concluded that the use of TDSC had promoted earlier and better tendon repair in this rat model [90]. Pascual-Garrido et al. reported on eight patients with patellar tendinopathy where BMAC was used. A 5-year follow-up revealed significantly higher Tegner score, international knee documentation committee (IKDC) score, and symptoms and sports subscales of the knee injury and osteoarthritis outcomes score (KOOS). They also reported that most patients said that they would have the procedure again if they had the same problem in the opposite knee [91]. Clarke et al. conducted a randomized controlled trial to compare skin-derived tenocyte-like collagen-producing cells to autologous plasma for refractory patellar tendinopathy. There was a significantly greater improvement of 8.1 points in the VISA score for patellar tendon in the cell group. Of note, one patient in the cell group had a late rupture and underwent surgery [92] (Table 45.2).

Fact Box

There is evidence to support the use of PRP injections in persistent patellar tendinopathy. Although, one recent level-I study has created doubt regarding this issue. More high-quality research will shed light on the precise indications, timing, dosing, and other relevant parameters in the athlete. Preliminary evidence suggests that cellbased therapies may play a role in the management of patellar tendinopathy.

45.3.2 Achilles Tendon Pathology

45.3.2.1 Achilles Tendinopathy

Achilles tendinopathy in the athlete can present in escalating severity, from a dull pain to a debilitating injury precluding play. Many conservative treatments have been introduced; however, management of Achilles tendinopathy remains a challenge in many athletes. A preclinical study by Solchaga et al. compared the effect of an intratendon delivery of recombinant human plateletderived growth factor-BB (rhPDGF-BB), PRP, and corticosteroids in a rat Achilles tendinopathy model. Their results demonstrated increased stiffness and load-to-failure in the rhPDGF-BB when compared to the other groups [93].

Several prospective randomized controlled trials of LR-PRP injections for Achilles tendinopathies have failed to support its efficacy [94–96]. De Vos et al. randomized 54 patients, aged 18-70, with chronic Achilles tendinopathy to receive eccentric exercises with either an LR-PRP injection or a saline injection. They concluded that no greater improvement was observed in pain or activity level with the use of LR-PRP. DeJonge et al. performed a follow-up trial on the same patient population demonstrating similar results, including no difference in tendon appearance as viewed with ultrasonography at 1-year follow-up [97]. Similarly, a randomized controlled study performed by Krogh et al. found no improvement in Achilles VISA scores following a PRP injection when compared to a saline injection. They did, however, report a significant increase in tendon thickness in the PRP group [98].

Boesen et al. have also performed a randomized double-blinded prospective trial assessing the efficacy of PRP for the management of Achilles tendinopathy in 60 patients, aged 18–59. They compared the efficacy of eccentric exercises with either (1) a high-volume injection (HVI) of steroids, saline, and local anesthetics, (2) four PRP injections each 14 days apart, or (3) a placebo (a few drops of saline injected under the skin). Both the HVI and PRP group were found to be effective in reducing pain, improving activity level and reducing tendon thickness and vascularity [99]. Of note, these studies have not targeted the professional athlete population and perhaps may not be generalizable to this patient population. Also, for the elite athlete, reduced tendon thickness can potentially result in decreased strength and velocity, as well as harbor a risk for the dreadful Achilles tendon rupture.

There is limited evidence to support the use of cell-based therapy in Achilles tendinopathy. Usuelli et al. conducted a randomized controlled trial comparing PRP to adipose-derived stromal vascular fraction (SVF) for the management of Achilles tendinopathy. They reported significantly better functional and pain scores at 15 and 30 days in the SVF group (P < 0.05); however, no significant differences were measured between the groups in later follow-ups [100] (Table 45.3).

atellar tendinopathy
ofp
e management e
the
s in
gic
olo
idc
f orth
studies o
Ŀ
leve
ofl
Characteristics
Table 45.2

			Comula ciza Intervention detoile		Samula ciza	0170	Intervention dataile		Munchan			
	J			E	Dampic T	0120			Number	=	- -	
Author	Year of publication		Athletes Mean age	Type of intervention	Tested Contro. group group	Control group	Tested group	Control group	ot injections	Follow-up (months)	Favorable result	Results
Vetrano et al.			PRP-26.9, control-26.8	PRP		23	2 mL PRP	ESWT	°0	12	Yes	Significantly better VISA-P, VAS, and modified Blazina scale in the PRP group
Dragoo et al.	2014	°N	PRP-28, control-40ª	LR-PRP	9	13	3 mL bupivacaine → 6 mL LR-PRP + dry needling	3 mL bupivacaine + dry needling	_	v	Yes	Significantly better VISA-P at for 12 weeks for the PRP group, no difference in 26 weeks. Significantly better Lysholm score for the control group at 26 weeks
Scott et al.	2015	Yes	LR-PRP-32, LP-PRP-33, NS-31	PRP PRP	1919	19	Two groups: 1. 2 mL Lidocaine \rightarrow 3.5 mL LR-PRP + rehabilitation 2. 2 mL Lidocaine \rightarrow 3.5 mL LP-PRP + rehabilitation	2 mL Lidocaine → 3.5 mL NS + rehabilitation	-	12	Ŷ	No significant change in VISA-P, pain scores or global rating of change among the 3 treatment groups at all time points
Clarke et al.	2011	°N N	36	Skin-derived tenocyte-like cells	33	27	Skin-derived tenocyte-like cells + autologous plasma	Autologous plasma	_	o	Yes	Significantly better VISA-P scores and faster improvement in the tested group. One patient in cell group had late patellar tendon rupture
Abbrevia analog sc ªSignifice	tions: <i>ESWT</i> ale, <i>VISA-P</i> V ant difference	extracorpo Victorian I in age bet	Abbreviations: <i>ESWT</i> extracorporeal shock wave therapy, <i>NS</i> norma analog scale, <i>VISA-P</i> Victorian Institute of Sport Assessment-Patella "Significant difference in age between groups ($P = 0.04$)	we therapy, $N_{\rm r}^{\rm c}$ rt Assessment- P = 0.04)	S normal Patella	saline, F	'RP platelet-rich pla	Abbreviations: <i>ESWT</i> extracorporeal shock wave therapy, <i>NS</i> normal saline, <i>PRP</i> platelet-rich plasma, <i>LP-PRP</i> leukocyte-poor PRP, <i>LR-PRP</i> leukocyte-rich PRP, <i>VAS</i> visual analog scale, <i>VISA-P</i> Victorian Institute of Sport Assessment-Patella 'Significant difference in age between groups (<i>P</i> = 0.04)	yte-poor PF	RP, <i>LR-PRP</i>	leukocyte-ri	ich PRP, VAS visual

Table 45.3 Characteristics of level-1 studies	haracteristi	cs of h	evel-	l studies of ortho	biologics 11	1 the	manê	of orthobiologics in the management of Achilles pathologies	hologies			
Achilles DeJo tendinopathy et al.	DeJonge 2011 No 49.7 et al.	2011	No	49.7	LR-PRP	27	27	27 27 4 mL LR-PRP	4 mL NS	1 12	No	1 12 No No significant difference in VISA-A or sonographic parameters
Achilles tendinopathy	Kearney et al.	2013	No	2013 No PRP-47.8, control-49.9	PRP	10	10	10 10 3–5 mL PRP	Eccentric loading program 1	1 6	6 No	No significant difference in VISA-A
Achilles Krog tendinopathy et al.	4	2016	No	2016 No PRP-46.7, NS-51.8	LR-PRP	12 12		10–15 mL Lidocaine → 6 mL LR-PRP	$10-15 \text{ mL Lidocaine} \rightarrow 1$ 6 mL NS		No	3 No No significant difference in VISA-A. Significantly increased tendon thickness in PRP group
Achilles tendinopathy	Boensen et al.	2017	°Ž	2017 No PRP-43.1, HVI-41.9, placebo-40.9	LP-PRP	20	(1) 20 (1) 20 20 20 20 20 20 20 20 20 20 20 20 20	 4 mL LP-PRP + eccentric exercise 	Two groups: 4 1. HVI—10 mL bupivacaine +20 mg methylprednisolone + ~40 mL NS + eccentric exercise 2. A few drops of NS under skin + eccentric exercise	4 6	Yes	6 Yes HVI and PRP more effective in reducing pain (VAS), improving activity level (VISA-A), reducing tendon thickness and intra-tendinous vascularity. HVI may be better than PRP in the short term
Achilles tendinopathy	Usuelli et al.	2017	Ň	2017 No SVF-47.3, PRP-46.6	Adipose derived SVF vs. LR-PRP	21	23	4 mL SVF	4 mL LR-PRP 1	9	Yes	 6 Yes Better VAS, AOFAS Ankle- Hindfoot score and VISA-A in both groups. Significantly better early (15 and 30 days) improvement in the SVF group. No difference in later follow-up
Achilles tendon rupture	Zou et al.	2016	No	2016 No PRP-30.2, control-28.9	LR-PRP	16 20	20	3-4 mL LR-PRP + Achilles tendon repair	Achilles tendon repair 1	1 24		Yes Significantly better SF-36, Leppilahti scores and ankle ROM for the LR-PRP group
Abbreviations: <i>LR-PRP</i> leukoc	AOFAS AI	nerica RP, <i>SV</i>	n Ort T stre	hopaedic Foot a omal vascular fra	nd Ankle S iction, VAS	ociety visua	/, <i>H</i> Λ 1 ana	I high-volume injectio log scale, VISA-A Victo	Abbreviations: AOFAS American Orthopaedic Foot and Ankle Society, HVI high-volume injection, NS normal saline, PRP platelet-rich plast LR-PRP leukocyte-rich PRP, SVF stromal vascular fraction, VAS visual analog scale, VISA-A Victorian Institute of Sport Assessment-Achilles	let-rio ent-A	ch pl vchill	Abbreviations: AOFAS American Orthopaedic Foot and Ankle Society, HVI high-volume injection, NS normal saline, PRP platelet-rich plasma, LP-PRP leukocyte-poor PRP, LR-PRP leukocyte-rich PRP, SVF stromal vascular fraction, VAS visual analog scale, VISA-A Victorian Institute of Sport Assessment-Achilles

Table 45.3 Characteristics of level-I studies of orthobiologics in the management of Achilles nathologies

45.3.2.2 Achilles Tendon Rupture

Complete rupture of the Achilles tendon is a devastating injury, with only 61.1–68% of professional National Basketball Association (NBA) players returning to play at a professional level [101, 102]. Most NBA players who do return to play suffer from a decline in performance, games, and minutes played when compared to preinjured levels [101, 102].

Several preclinical studies have supported the potential benefit of platelets, PDGF, and tendon stem cells in promoting healing of injured Achilles tendon in rats and rabbits [103–111]. However, caution should be taken when trying to translate these results to humans, as differences between the species such as Achilles tendon size and loading can dramatically affect outcome [110, 112, 113]. Moreover, other studies have not shown positive effects in a long-term follow-up [114].

Several clinical studies assessed the efficacy of adding PRP to surgical Achilles tendon repair. Schepull et al. performed a randomized, singleblinded, controlled trial of 30 patients undergoing Achilles tendon repair. Sixteen patients were injected with 10 mL of PRP to the rupture site during primary repair and 14 were not. They found no significant differences in elasticity modulus or heel raise index. They did, however, report significant lower Achilles Tendon Total Rupture Score in the PRP group, suggesting a detrimental effect associated with the use of PRP (P = 0.014) [115]. De Carli et al. performed Achilles tendon repair using mini-open technique in 30 patients and tested the addition of two injections of PRP (one during surgery and another 14 days later). They reported no difference in structural and functional outcomes [116].

Sanchez et al. published a small case–control study of 12 athletes, in which 6 athletes were treated with preparation rich in growth factors (PRGF) during primary Achilles tendon repair. They reported earlier recovery of range of motion (ROM) and return to training activity [117]. Zou et al. performed a prospective study (n = 36) using LR-PRP as biologic augmentation to Achilles tendon repair with a 2-year follow-up. They reported improved functional outcomes

(ankle ROM, Leppilahti score, and the SF-36 score) in the PRP group in both short- and mid-term follow-ups [118].

Literature reporting on biologic augmentation using cell-based therapy to Achilles tendon repair is scarce. Stein et al. reviewed retrospectively 27 patients (28 tendons) treated with open Achilles repair augmented with BMAC. Ten patients were injured while playing basketball. Mean follow-up was 29.7 months. Twenty-five (92%) patients returned to their sporting activity at an average of 5.9 months postoperatively. Mean Achilles Tendon Rupture Score was 91 [119].

Fact Box

Current best evidence does not support the use of PRP or cell-based therapies for the management of chronic Achilles tendinopathy and for augmentation during primary suture repair of Achilles tendon rupture.

45.3.3 Plantar Fasciitis

The plantar fascia is prone to injury in basketball players due to the ballistic nature of motion required during the game, while jumping, running, cutting, and changing pace [120–123]. More specifically, Pau et al. demonstrated a significant increase in plantar peak pressure in women basketball players while attempting three-point shots and lay-ups [124]. Injuries can present either as a result of an acute injury or a more gradual presentation of chronic symptoms accompanied by acute exacerbations. The first line of treatment for plantar fasciitis in athletes is conservative management with rest, plantar fascia-specific stretching, NSAIDs, foot orthosis, and shock wave therapy [125]. When more conservative measures fail and when early return to play is sought, several local injections can be offered. Several injectables have been studied including Botulinum Toxin Type A (BTX-A) [126], corticosteroids [126], platelet-rich plasma (PRP) [127, 128], and amniotic-derived stem cells [129-132].

45.3.3.1 Corticosteroids

Corticosteroids are still commonly used for plantar fasciitis with 89% of the American Orthopaedic Foot and Ankle Society (AOFAS) surgeons performing an average of 13.9 injections per year [133]. Studies suggest short-term pain relief up to 3 months [134, 135], and better results with lower recurrence rates when ultrasound guidance is utilized [136]. However, high rates of plantar fascia rupture (53.7%) and fat pad atrophy have been reported following corticosteroids injections [9, 137–140]. In an effort to achieve better outcomes and mitigate the concerns regarding the adverse effects of corticosteroids, several injectables have been compared to corticosteroids.

45.3.3.2 Botulinum Toxin Type A (BTX-A)

Elizondo-Rodriguez et al. performed a randomized, double-blinded study, comparing BTX-A injection to the gastrocnemius muscle and a dexamethasone isonicotinate injection to the plantar fascia in 36 patients with plantar fasciitis. They found that the BTX-A group had a more rapid and sustained improvement in the functional scores measured [126].

45.3.3.3 PRP

Several level-I and level-II studies have compared the efficacy of PRP or corticosteroids injection for the treatment of plantar fasciitis [127, 141–153]. Most studies reported favorable outcomes of PRP over corticosteroids [127, 143, 145, 146, 149-153]. This statement was supported by two recent meta-analyses published by Singh et al. and Yang et al. [154, 155] Singh et al. performed a meta-analysis of 10 studies comparing PRP and corticosteroids for plantar fasciopathy. They concluded that PRP injections were associated with improved pain and functional scores at 3-months follow-up (p = 0.04 and p = 0.03, respectively), but there were no differences at 1-, 6-, and 12 months follow-ups [154]. Yang et al. included nine randomized controlled studies in their meta-analysis. They found greater long-term (24 weeks) pain relief with PRP injections corticosteroids when compared to (p = 0.03). However, there was no difference in pain relief in short (4 weeks) and intermediate (12 weeks) follow-up (p = 0.51 and p = 0.44, respectively), and also no difference in functional outcomes was observed (p > 0.05) [155]. The efficacy of a PRP injection for chronic plantar fasciitis was also compared to a platelet-poor plasma (PPP) injection in a study performed by Malahias et al. They reported significant improvement in pain relief and functional outcomes at 3and 6-months follow-up in both groups. There was no significant difference between the two treatment modalities [156]. Due to the small sample sizes, relatively short follow-up periods, and the lack of data regarding adverse effects in most of these studies, large-scale high-quality studies are warranted.

45.3.3.4 Amniotic-Derived Products

A few studies investigated the role of amnioticderived products for the treatment of plantar fasciitis. Cazzell et al. conducted a multicenter single-blinded, randomized, controlled trial to evaluate the safety and efficacy of micronized dehydrated human amniotic/chorionic membrane (mDHACM) for the treatment of plantar fasciitis. Fourteen sites enrolled 145 patients to receive one injection of either mDHACM or saline. At 3-months follow-up, there was a significantly greater decrease in VAS scores in the mDHACM group (76%) compared to the control group (45%) (p < 0.0001). Greater reduction in the Foot Function Index-Revised (FFI-R) scores was also observed in the mDHACM group (p = 0.0004). There were four serious adverse events that were determined as unrelated to the study procedures. Two patients in the treatment group complained of postinjection pain and one patient reported postinjection itching [132]. Zelen et al. published a randomized, controlled, single-blinded study reporting on 45 patients with chronic plantar fasciitis. Patients were randomized to receive 2 milliliters (mL) of 0.5% marcaine with either saline, 0.5 mL mDHACM, or 1.25 mL mDHACM. At 1-week follow-up, increase in AOFAS hindfoot scores was 2.2 for the control group and 38.7 and 33.7 for the 0.5 mL mDHACM and 1.25 mL mDHACM, respectively. At 8-weeks follow-up,

AOFAS scores were 12.9, 51.6, and 53.3, respectively. The mDHACM groups showed a significantly greater increase when compared to the control (p < 0.001 for all), but there was no dose-related difference between the two mDHACM groups [131]. Hanselman et al. performed a randomized, controlled, doubleblinded trial comparing one or two injections of cryopreserved human micronized amniotic membrane (c-hAM) versus corticosteroids for patients with plantar fasciitis. Nine patients were randomized to receive c-hAM, and 14 patients were randomized to receive a corticosteroid injection. Patients were offered to undergo a second injection at 6-weeks followup and three patients from each group elected to do so. While the majority of outcome measures did not demonstrate a significant difference between the groups of patients who received one injection, patients receiving two injections of c-hAM had a greater improvement in Foot Health Status Questionnaire (FHSQ) pain score at 18 weeks (p = 0.0113) [129]. Werber performed a prospective, open-label case series using a cryopreserved micronized amniotic membrane and amniotic fluid product (PalinGen SportFLOW) in 44 patients with plantar fasciitis and/or Achilles tendinopathy. By the fourthweek postinjection, there was a significant decrease in the visual analog scale (VAS) (p < 0.001). Pain relief was sustained for the remainder of the study (up to 12 weeks). No adverse events were reported by any of the patients [130]. Early results of amniotic-derived injections for plantar fasciitis are encouraging. Further studies will hopefully allow determining the true role of these novel injectables (Table 45.4).

45.3.4 Rotator Cuff Pathology

Several level-I studies assessed the efficacy of PRP for the management of rotator cuff tendinopathy [157–160]. Rha et al. performed a doubleblinded, randomized, controlled study comparing two injections of LR-PRP to two dry needling sessions for rotator cuff; they report better Shoulder and Disability Index (SPADI) Scores from 6 weeks to 6 months (17.7 vs. 29.5, p < 0.05) and reduced pain in the LR-PRP group [159]. Kesikburun et al. compared LR-PRP injection to a saline injection for rotator cuff tendinopathy with a 1-year followup. They have found no difference in Western Ontario Rotator Cuff Index [WORC], SPADI, or VAS of shoulder pain with the Neer test at 1-year follow-up (p = 0.174, p = 0.314 and p = 0.904,respectively) [157]. A recent systematic review of randomized controlled trials concluded that PRP may not be beneficial in the short term for rotator cuff disease. They did however state that this interpretation may be confounded by the lack of reporting of the cytology and characteristics of PRP [161] (Table 45.5).

Augmentation of rotator cuff repair with platelet-rich fibrin matrix (PRFM) has also been studied by several high-quality studies [162–182]. Saltzman et al. and Filardo et al. performed meta-analyses that demonstrated no improvement in clinical outcomes or retear rates with PRP augmentation [183, 184].

Hernigou et al. compared outcomes of rotator cuff repair with (n = 45) and without (n = 45)augmentation of BMAC derived from the iliac crest. At 6 months, 100% of the BMAC group demonstrated a healed rotator cuff on MRI, compared to 67% in the control group. Moreover, at 10-years follow-up, they found less additional ruptures in the BMAC group [71]. Kim et al. studied the effect of a single BMAC-PRP injection (n = 12) vs. rotator cuff exercise (n = 12) for rotator cuff tear. The BMAC-PRP group had lower VAS in 3 months (p = 0.039), but not in 3 weeks (p = 0.147). American Shoulder and Elbow Surgeons (ASES) scores increased significantly more in the BMAC-PRP group at 3 months (p = 0.011) [185] (Table 45.6).

Take-Home Messages

 There is sufficient evidence to recommend the use of PRP for patellar tendinopathy that is refractory to a first line of conservative treatment and that it is considered a safe treatment option. Although, recent level-I study has raised doubts regarding the benefits of PRP for patellar tendinopathy.

		Results	No difference in VAS, AOFAS, and FADI scores.	At 12-months the PRP group had better VAS, AOFAS, and roles- Maudsley scores. At 3- and 6-months follow-ups there was no significant differences between the groups	At 3-months follow-up, the PRP group had significantly higher AOFAS scores. Other comparisons between PRP and CS were not statistically significant	(manimina)
		Favorable result	No	Yes	Yes	
		Follow-up (months)	4	12	ς	
		Number of injections	1	_	_	
1115	tails	Control groun	2 mL Lidocaine +2 mL dexamethasone	40 mg triamcinolone + Levobupivacaine hydrochloride	2 mL methyl- prednisolone or NS	
of ormobiologics in the management of plantar fascilits	Intervention details	Tested oronn	Lidocaine +0.45 mL 10% Ca ⁺² Gluconate +3 mL PRP	2.5 mL PRP	2.5-3 mL PRP	
nanagemei	e size	Tested Control		30	25	
s in the r	Sample size		14	30	25	
ormobiologic		Type of intervention	PRP	LR-PRP	PRP	
		Mean age	44.8	55.6	PRP-30.7, CS-34.9, NS-35.5	
s of level		Athletes	No	°Z	°Z	
able 45.4 Characteristics of level-1 studies		Year of Athletes	2016	2015	2016	
lable 40.4		Author	Acosta- Olivo et al.	Jain et al.	Mahindra et al.	

Follow-up Favorable (months) result Results 24 Yes Significantly	Z	Yes
Number of injections		
Tested group Control group 6 mL 6 mL bunivacaine	L PRP	L PRP L PRP acaine PRP
Control group 20		$\begin{array}{c} \xrightarrow{\text{org}} 3 \text{ mL Pl} \\ \xrightarrow{\text{org}} 3 \text{ mL Pl} \\ \xrightarrow{\text{org}} PRP \\ \xrightarrow{\text{org}} 30 \qquad 5 \text{ mL PRP} \end{array}$
Type of Tested intervention group LR-PRP 20		LR-PRP 25 LR-PRP 30
	DRP.37 5 1 R	PRP-37.5, LR CS-38.5 LR Not LR Range
Year of publication Athletes Mean age 2014 No PRP-51, CS-59		3 2 No
Year of Author publicat Monto 2014 et al.		Sherpy 2015 et al. 2013 Tiwari 2013 et al.

574

Zelen et al. 2013 No 1.51, 2.56, 1.53, mDHACM 1.15, 1.15, mL, 1.15,	n v o Me	ence for ion. HSQ ts 2	n M	c wave human
Zelen et al. 2013 No 1.51, 3.56, 1	Jreater lecrease i /AS and FJ-R sco n the nDHACN groups. N lifference etween th nDHACN	No differe n most utcomes ne inject Greater Fl or patient eceiving -hAM njections	Greater lecrease i /AS and FFI-R in t nDHACN mDHACN troup at	eal shock ydrated 1
Zelen et al. 2013 No 1.51, NS-50, NS-5		Z.3 0 0 0 1 2 3.3		racorpor ized deh scale
Zelen et al. 2013 No 1.51, logithm DiHACM 1.15 mL 0.5% logithm 1 2 Refer et al. NS-50, logithm 2.15, logithm 2.15 mL 0.5% logithm 1.125 mL 0.5% logithm 1.25 mL 0.5% logithm 1.25 mL 0.5% logithm 2.05 mL mDHACM 2.05 mL mDHACM <td>Yes</td> <td>Yes</td> <td>Yes</td> <td>SWT ext microni analog s</td>	Yes	Yes	Yes	SWT ext microni analog s
Zelen et al. 2013 No 1.51, 2.56, 2.56, 1.125 mL mDHACM 1.15 marcaine + mDHACM Marcaine + 1.125 mL NS 1 2 Hanselnan 2.14 No 51 c-hAM 2 c-hAM ± DepoMedrol ± 12 4. Hanselnan 2014 No 51 c-hAM 9 14 c-hAM ± DepoMedrol ± 12 4. Cazzel 2018 No 51 c-hAM 9 14 c-hAM ± DepoMedrol ± 12 4. Cazzel 2018 No mDHACM 73 72 ImL 3 5		Ś		eroids, E DHACM S visual
Zelen et al. 2013 No 1.51, 2.56, NS-50, mDHACM 1.15 15 15 2 mL 0.5% Marcsine + mDHACM 1125 mL NS Hanselman 2014 No 51 c-hAM 9 14 chAM ± 125 mL NS Hanselman 2014 No 51 c-hAM 9 14 chAM ± DepoMedrol ± 12 Cazed 2018 No 51 c-hAM 9 14 chAM ± DepoMedrol ± 12 Cazed 2018 No 51 c-hAM 7 14 cpAM ± DepoMedrol ± 12 Cazed 2018 No 51 c-hAM 7 1mL NS 1	0	4	ω	orticosto aire, <i>m</i> PRP, <i>VA</i>
Zelen et al. 2013 No 1. 51, 3.56, NS-50, mDHACM 1. 15 15 2 mL 0.5% Marcaine + mDHACM 2 m. 0.5% at 2.5 mL NS Hanselman 2 014 No 51 c-hAM 2 0.5 mL mDHACM +1.25 mL NS Hanselman 2014 No 51 c-hAM 9 14 chAM ± DepoMedrol ± repeat et al. 2014 No 51 c-hAM 9 14 chAM ± DepoMedrol ± repeat ct al. 2014 No 51 c-hAM 9 14 chAM ± DepoMedrol ± repeat repeat injection at 6 weeks ct al. 2018 No mDHACM 73 72 1 mL NS ct al. -53 -53 mDHACM 73 72 1 mL NS Abbreviations: AfD/ Foot and Ankle Society, c-fMM expopreserved human aminotic membran 1 mDexpopreserved human aminotic membran 1 mL NS	_	1/2	_	le, CS Co uestionn /te-rich I
Zelen et al. 2013 No 1. 51, NS-50, mDHACM 1. 15, 2. 15, Marcaine + Marcaine + 2. 0.5 mL Marcaine + Marcaine + 2. 0.5 mL Hanselman 2014 No 51 c-hAM ± CehAM ± PepoMedro repeat Hanselman 2014 No 51 c-hAM ± DepoMedro repeat Cazzel 2014 No 51 c-hAM ± DepoMedro repeat Cazzel 2018 No 51 c-hAM ± DepoMedro repeat Cazzel 2018 No 51 c-hAM ± DepoMedro repeat ct al. 2018 No 51 c-hAM ± No ct al. 2018 No 51 mDHACM f Abbreviationst 2018 MDHACM 73 72 1 mL Abbreviationst 2018 No Tobe devices f f	S	l± ion at		nembrar (tatus Q leukocy
Zelen et al. 2013 No 1.51, isolation inDHACM 2.15, isolation inDHACM Amarcaine + Marcaine + Mar	L 0.5% caine 5 mL N	oMedro at inject seks	LNS	miotic m Health S LR-PRP
Zelen et al. 2013 No 1. 51, mDHACM 2. 15 Marcaine + 1. 1.25 mL NS-50 2. 56, 1. 51, Marcaine + 1. 1.25 mL Marcaine 2. 56, NS-50 2. 15 1. 1.25 mL mDHACM Hanselman 2014 No 51 c-hAM 9 14 c-hAM ± Parselman 2014 No 51 c-hAM 9 14 c-hAM ± repeat injection at 6 weeks 6 for weeks for weeks for weeks det al. 2018 No mDHACM 73 72 mDHACM det al. -53 -53 mDHACM 73 72 mDHACM det al. -53 -53 mDHACM 73 72 mDHACM Abbreviations ADFevot and Ankle Disability Index, FF1-R Foot Function Index-Revised, FH3C 73 72 mDHACM det al. -53 -53 24 Proceserved hurder 25 mDHACM Abbreviation 104 Distributer, FF1-R Foot Function Index, FF1-R Foot Function Index PR Poiseerved hurd		Dep repe 6 we	1 1 1	Toot Foot Front PRP, 1
Zelen et al. 2013 No 1.51, NS-50 mDHACM 1.15 15 2 mL 1.1 mr 2.56, NS-50 2.56, NS-50 2.15 Aarcs 2.15 Marcs 1.1 NS-50 2.56, NS-50 2.15 2.15 Marcs 2.01 No 51 c-hAM 9 14 c-hAM et al. 2014 No 51 c-hAM 9 14 c-hAM et al. 2018 No mDHA 9 14 c-hAM et al. 2018 No mDHA 73 72 1mL et al. -53 -53 mDHACM 73 72 1mL et al. -53 -53 mDHACM 73 72 1mL	0.5% aine + L.25 mL DHACM DHACM DHACM	M ± t ion at ks	ACM	rved hur , <i>FHSQ</i> yte-poo
Zelen et al.2013No1. 51,mDHACM1. 1515Rene et al.2. 56,NS-50,2. 56,2. 1521514Hanselman2014No51c-hAM914et al.2014No51c-hAM914et al.2018No51c-hAM7372cazzel2018NomDHA7372et al.2018NomDHA7372Abbreviations: ADFAS American Orthopaedic Foot and Ankle Society, <i>FAD1</i> Foot and Ankle Society, <i>C-MAM</i> cr7372Abbreviations: ADFAS American Orthopaedic Foot and Ankle Society, <i>FAD1</i> Foot and Ankle Disability Index, <i>FTPA</i> Foot Function Index-3172annion/chorion membrane, NS normal saline, <i>PRP</i> platelet-rich plasma, <i>LP-PRI</i> 404040	2 mL Marc: 1. 1. 2. (mE	c-hAl repea inject 6 wee	1 mL mDH	yoprese Revised
Zelen et al.2013No1. 51,mDHACM1. 152. 56,NS-50,NS-50,2. 152. 15Naselman2014No51c-hAM9Hanselman2014No51c-hAM9et al.2018No51c-hAM73ct al.2018NomDHA73et al.2018NomDHA73Abbreviations:2018NomDHA73Abbreviations:2018NomDHA73Abbreviations:Ankle Disability Index, FT1-R Foot FunctionAnkle Disability Index, FT1-R Poot Functionannion/chorion membrane, NS normal saline, PRP platelet-rich plasma	15	14	72	<i>c-hAM</i> cr Index—
Zelen et al. 2013 No 1. 51, NS-56, NS-56, NS-50 mDHACM Hanselman 2014 No 51 c-hAM Hanselman 2014 No 51 c-hAM et al. 2018 No mDHA Cazzel 2018 No mDHA det al. -53 c-for mDHA	2. 15	6	73	society, e function
Zelen et al.2013No1. 51,mDH $2.56,$ $2.56,$ $2.56,$ $NS-50$ $S.56,$ $NS-50$ Hanselman 2014 No 51 $c-hAl$ tet al. 2014 No 51 $c-hAl$ et al. 2014 No 51 $c-hAl$ et al. 2018 No DHA $mDHA$ et al. 2018 No $mDHA$ Abbreviations: $AOFAS$ American Orthopaedic Foot and therapy. $FADI$ Foot and Ankle Disability Index, $FFI-A$ ammion/chorion membrane, NS normal saline, PRP plat	ACM	7	ACM	Ankle S 7 Foot F elet-rich
Zelen et al. 2013 No 1. 51, 2. 56, NS-50 Hanselman 2014 No 51 Hanselman 2014 No 51 et al. 2018 No 73 et al. 2018 No 73 Abbreviations: ADbreviations: ADbreviations: Ankle Disability Index annion/chorion membrane, NS normal saline, P	HQu	c-hAl		oot and , <i>FFI-F</i>
Zelen et al. 2013 No 2. Hanselman 2014 No 51 Hanselman 2014 No 51 et al. 2018 No m et al. 2018 No m Abbreviations: A0FAS American Ortho 5-5	1. 51, 56, S-50		DHA M~49CS 3	paedic Fe ity Index saline, P
Zelen et al. 2013 No Hanselman 2014 No et al. 2018 No ct al. 2018 No Abbreviations: AOFAS America therapy, FADI Foot and Ankle amnion/chorion membrane, NS	ΝŽ	51	-5, C B.	n Ortho Disabil normal
Zelen et al. 2013 Hanselman 2014 Hanselman 2014 et al. 2018 Abbreviations: A0FAS A Abbreviations: A0FAS A Abbreviations: A0FAS A Atherapy, FADI Foot and amnion/chorion membra	°Z	°Z	No	America Ankle me, NS 1
Zelen et al. 2 Hanselman 2 et al. 2 et al. 2 Abbreviations: therapy, <i>FAD1</i> amnion/chorior	013	014	018	AOFAS F Foot and 1 membra
Zelen e Hanselı et al. Cazzel et al. therapy, amnion//	t al. 2			ations: FADI
	Zelen e	Hansel: et al.	Cazzel et al.	Abbrevi therapy, amnion/

					0,			fundaum				
					Sample size	size	Intervention details	details	Number			
	Year of			Type of		Tested Control Tested	Tested	Control	of	Follow-up Favorable	Favorable	
Author	publication Athletes Mean age	Athletes	Mean age	intervention	group	group	group	group	injections (months)	(months)	result	Results
Rha et al.	2013	No	PRP-52.2,	LR-PRP	20	19	<1 mL	<1 mL	2	9	Yes	Better Shoulder and
			control-53.9				Lidocaine	lidocaine				Disability Index
							$\rightarrow 3 \text{ mL}$					Scores and reduced
							LR-PRP					pain in the PRP group
Kesikburun 2013	2013	No	PRP-45.5,	LR-PRP	20	20	1 mL	1 mL	1	12	No	No difference in
et al.			NS51.4				lidocaine	Lidocaine				WORC, SPADI, or
							$\rightarrow 5 \text{ mL}$	$\rightarrow 5 \text{ mL}$				VAS of shoulder pain
							LR-PRP	NS				with the Neer test at
												1-year follow-up
Ilhanli et al. 2015	2015	No	PRP-59.2,	LR-PRP	30	32	6 mL	Physical	1	12	Y/N	PRP group had
			control-59.7				LR-PRP	therapy				significantly better
												DASH scores;
												however, the physical
												therapy group had
												significantly better
												ROM and VAS
Nejati et al. 2017	2017	No	PRP-52.5,	LR-PRP	22	20	4 mL	Physical	2	6	No	Physical therapy
			control-53.9				LR-PRP	therapy				group had superior
												functionality, ROM,
												and decreased pain in
												the first and third
												months
Abbreviation	s: DASH Disa	ubilities of	Arm Shoulder an	nd Hand questi	onnaire,	NS norma	aline, <i>PRP</i>	platelet-rich l	olasma, LP-1	PRP leukocy	te-poor PRF	Abbreviations: DASH Disabilities of Arm Shoulder and Hand questionnaire, NS normal saline, PRP platelet-rich plasma, LP-PRP leukocyte-poor PRP, LR-PRP leukocyte-rich
PRP, KOM ra	nge of motior	n, <i>SPADI</i> S	PRP, ROM range of motion, SPADI Shoulder and Disability Index, VAS visual analog scale, WORC Western Ontario Rotator Cutf Index	ability Index, V	AS visua	l analog s	cale, WURC V	Vestern Untar	io Rotator C	utt Index		

R. Gilat et al.

Table 45.6	Characteristic	s of level	Table 45.6 Characteristics of level-I studies of orthobiologics in the management of rotator cuff repair	biologics in th	e manag	ement of r	otator cutt repair					
					Sample size	size	Intervention details	S	Number			
	Year of			Type of	Tested	Tested Control		Control	of	Follow-up	Favorable	
Author	publication		Athletes Mean age	intervention	group	group	Tested group	group	injections	(months)	result	Results
D'Ambrosi	2016	No	PRP-57.9,	PRP	20	20	16 mL	Repair	1	9	Yes	PRP leads to a
et al.			control —02				PKP + repair	alone				reduction in pain during a short-term follow-up.
Ebert et al.	2017	No	PRP-59.7,	LP-PRP	30	30	2-4 mL	_	2	42	Y/N	Reduced pain and
			control-59.5				LP-PRP + repair	alone				maximal abduction
												strength at midterm. No additional henefit
												to tendon integrity.
Holtby	2016	No	PRP59,	LP-PRP	41	41	7 mL	Repair	1	6	No	PRP had short-term
et al.			control-59				PRP + repair	alone				effect on pain;
												however, no
												significant impact on
												patient-related
												outcomes or
												structural integrity
Malavolta	2014	No	PRP-55.3,	LR-PRP	27	27	20 mL	Repair	1	24	No	No beneficial clinical
et al.			control-54				PRP + repair					results for PRP
Jo et al.	2015	No	PRP-60,	LP-PRP	37	37	3 mL PRP gel +	L	3	12	Yes	PRP group had
			control-60.9				repair	alone				significantly
												decreased re-tear rate
												and increased
												cross-sectional area
												of the supraspinatus,
												but not the speed of
		;			1	1					;	healing
Randelli	2011	No	PRP-61.6,	LR-PRP	26	27	6 mL ·	Repair	1	24	Yes	Early reduced pain
et al.			c.ec—lontrol				PKP + repair	alone				with PKP. Positive
												effect on healing of
												rotator cutf at
												long-term follow-up
Castricini	2011	No	PRP-55.2,	PRFM	43	45	PRFM + repair	Repair	1	16	No	PRFM did not
et al.			control-55.5					alone				improve rotator cuff healing
												C

 Table 45.6
 Characteristics of level-I studies of orthobiologics in the management of rotator cuff repair

(continued)

 Table 45.6
 (continued)

	ble	Results	PRFM group had improved integrity of the rotator cuff; however, no improvement in functional outcomes	No significant improvement in perioperative morbidity, clinical outcomes, or structural integrity	No beneficial effect in clinical outcome, anatomic healing rate, mean postoperative defect size, and tendon quality	-poor plasma
	Follow-up Favorable	result	No	No	No	P platelet
	Follow-ul	(months)	12	12	12	ch PRP. PP
Number	of	group injections (months) result	_	_	-	lenkocyte-ric
ls	Control of	group	Repair alone	Repair alone	Repair alone	I R-PRP
Intervention details		Tested group	PRFM + repair	PRFM clot + repair	PRFM + repair	Abbreviations: <i>PRFM</i> alarelet-rich fibrin matrix. <i>PRP</i> alarelet-rich alasma. <i>I P-PRP</i> leukocote-noor DRP / DRP / DRP / alarelet-noor alasma
e size	Tested Control	group	37	30	18	P_PRP 1
Sample size	Tested	group	39	30	17	l emale
	Type of	intervention group group	LR-PRFM 39	LP-PRFM	LR-PRFM 17	nlatalat-rich r
		Mean age	PRP—60, control—63	PRP—59.7, control—64.5	PRP— 65, control—66	hrin matrix DDD
		Athletes	No	No	No	lat rich fi
	Year of	publication Athletes Mean age	2012	2013	2016	c. DRFM nlat
		Author	Gumina et al.	Weber et al.	Zumstein et al.	Abbraviation

ب

- High-quality evidence supports the use of PRP injections for plantar fasciitis due to slightly greater efficacy compared to cortico-steroids, accompanied by a presumed lower complications rate.
- Current literature is conflicting and heterogenous regarding the use of PRP for rotator cuff pathology, Achilles tendinopathy, and for biologic augmentation of Achilles tendon repair.
- Studies reporting outcomes of cell-based therapies for the management of soft tissue injuries are limited. Early studies on amniotic-derived injectables for plantar fasciitis are promising but are not sufficient to support formal clinical recommendations at this point in time.
- In general, orthobiologics have yet to be thoroughly studied in specific soft tissue injuries in athletes in general and basketball players in particular; however many studies are on their way, and they will shed light on the future of this sprouting field.

References

- LaPrade RF, Dragoo JL, Koh JL, Murray IR, Geeslin AG, Chu CR. AAOS research symposium updates and consensus: biologic treatment of orthopaedic injuries. J Am Acad Orthop Surg. 2016;24(7):e62.
- Cole BJ, Frank RM. OrthoBiologics in sports medicine: real-time applications are Here, and future developments are promising! Clin Sports Med. 2019;38(1):xiii–xiv.
- Setayesh K, Villarreal A, Gottschalk A, Tokish JM, Choate WS. Treatment of muscle injuries with platelet-rich plasma: a review of the literature. Curr Rev Musculoskelet Med. 2018;11(4):635–42.
- 4. Nepple JJ, Matava MJ. Soft tissue injections in the athlete. Sports Health. 2009;1(5):396–404.
- Baxter JD, Forsham PH. Tissue effects of glucocorticoids. Am J Med. 1972;53(5):573–89.
- Levine WN, Bergfeld JA, Tessendorf W, Moorman CT III. Intramuscular corticosteroid injection for hamstring injuries: a 13-year experience in the National Football League. Am J Sports Med. 2000;28(3):297–300.
- Stahl S, Kaufman T. The efficacy of an injection of steroids for medial epicondylitis. A prospective study of sixty elbows. JBJS. 1997;79(11):1648–52.

- DaCruz D, Geeson M, Allen M, Phair I. Achilles paratendonitis: an evaluation of steroid injection. Br J Sports Med. 1988;22(2):64–5.
- Nichols AW. Complications associated with the use of corticosteroids in the treatment of athletic injuries. Clin J Sport Med. 2005;15(5):E370.
- Hussain ZB, Chahla J, LaPrade RF, Mandelbaum BR. Orthobiologics: today and tomorrow. In: Cartilage restoration. Berlin: Springer; 2018. p. 131–42.
- Mishra A, Woodall J Jr, Vieira A. Treatment of tendon and muscle using platelet-rich plasma. Clin Sports Med. 2009;28(1):113–25.
- Boswell SG, Cole BJ, Sundman EA, Karas V, Fortier LA. Platelet-rich plasma: a milieu of bioactive factors. Arthroscopy. 2012;28(3):429–39.
- Foster TE, Puskas BL, Mandelbaum BR, Gerhardt MB, Rodeo SA. Platelet-rich plasma: from basic science to clinical applications. Am J Sports Med. 2009;37(11):2259–72.
- 14. LaPrade RF, Geeslin AG, Murray IR, Musahl V, Zlotnicki JP, Petrigliano F, et al. Biologic treatments for sports injuries II think tank—current concepts, future research, and barriers to advancement, part 1: biologics overview, ligament injury, tendinopathy. Am J Sports Med. 2016;44(12):3270–83.
- Zhu Y, Yuan M, Meng H, Wang A, Guo Q, Wang Y, et al. Basic science and clinical application of plateletrich plasma for cartilage defects and osteoarthritis: a review. Osteoarthr Cartil. 2013;21(11):1627–37.
- Dhillon RS, Schwarz EM, Maloney MD. Plateletrich plasma therapy-future or trend? Arthritis Res Ther. 2012;14(4):219.
- 17. Marx RE. Platelet-rich plasma (PRP): what is PRP and what is not PRP? Implant Dent. 2001;10(4):225–8.
- Rughetti A, Giusti I, D'Ascenzo S, Leocata P, Carta G, Pavan A, et al. Platelet gel-released supernatant modulates the angiogenic capability of human endothelial cells. Blood Transfus. 2008;6(1):12.
- Fleming BC, Proffen BL, Vavken P, Shalvoy MR, Machan JT, Murray MM. Increased platelet concentration does not improve functional graft healing in bio-enhanced ACL reconstruction. Knee Surg Sports Traumatol Arthrosc. 2015;23(4):1161–70.
- LaPrade R, Goodrich L, Philipps J. Use of plateletrich plasma immediately post-injury to improve ligament healing was not successful in an in vivo animal model. Am J Sports Med. 2018;46(3):702–12.
- Fleming BC, Proffen BL, Vavken P, Shalvoy MR, Machan JT, Murray MM. Increased platelet concentration does not improve functional graft healing in bio-enhanced ACL reconstruction. Knee Surg Sports Traumatol Arthrosc. 2015;23(4):1161–70.
- Weibrich G, Hansen T, Kleis W, Buch R, Hitzler W. Effect of platelet concentration in platelet-rich plasma on peri-implant bone regeneration. Bone. 2004;34(4):665–71.

- Yoshida R, Cheng M, Murray MM. Increasing platelet concentration in platelet-rich plasma inhibits anterior cruciate ligament cell function in three-dimensional culture. J Orthop Res. 2014;32(2):291–5.
- 24. Scott A, LaPrade RF, Harmon KG, Filardo G, Kon E, Della Villa S, et al. Platelet-rich plasma for patellar tendinopathy: a randomized controlled trial of leukocyte-rich PRP or leukocyte-poor PRP versus saline. Am J Sports Med. 2019;47(7):1654–61.
- 25. Chahla J, Cinque ME, Piuzzi NS, Mannava S, Geeslin AG, Murray IR, et al. A call for standardization in platelet-rich plasma preparation protocols and composition reporting: a systematic review of the clinical orthopaedic literature. J Bone Joint Surg Am. 2017;99(20):1769–79.
- Kawase T. Platelet-rich plasma and its derivatives as promising bioactive materials for regenerative medicine: basic principles and concepts underlying recent advances. Odontology. 2015;103(2):126–35.
- 27. Cassano JMK, Ross KA, Fraser EJ, Goodale MB, Fortier LA Bone marrow concentrate and plateletrich plasma differ in cell distribution and interleukin 1 receptor antagonist protein concentration. Knee Surg Sports Traumatol Arthrosc 2016.
- Castillo TN, Pouliot MA, Kim HJ, Dragoo JL. Comparison of growth factor and platelet concentration from commercial platelet-rich plasma separation systems. Am J Sports Med. 2011;39(2):266–71.
- 29. Amable PR, Carias RB, Teixeira MV, da Cruz PI, Correa do Amaral RJ, Granjeiro JM, et al. Plateletrich plasma preparation for regenerative medicine: optimization and quantification of cytokines and growth factors. Stem Cell Res Ther. 2013;4(3):67.
- Dhurat R, Sukesh M. Principles and methods of preparation of platelet-rich plasma: a review and Author's perspective. J Cutan Aesthet Surg. 2014;7(4):189–97.
- Fontenot RL, Sink CA, Werre SR, Weinstein NM, Dahlgren LA. Simple tube centrifugation for processing platelet-rich plasma in the horse. Can Vet J. 2012;53(12):1266–72.
- 32. Dragoo JL, Braun HJ, Durham JL, Ridley BA, Odegaard JI, Luong R, et al. Comparison of the acute inflammatory response of two commercial platelet-rich plasma systems in healthy rabbit tendons. Am J Sports Med. 2012;40(6):1274–81.
- 33. McCarrel T, Fortier L. Temporal growth factor release from platelet-rich plasma, trehalose lyophilized platelets, and bone marrow aspirate and their effect on tendon and ligament gene expression. J Orthop Res. 2009;27(8):1033–42.
- 34. Sundman EA, Cole BJ, Fortier LA. Growth factor and catabolic cytokine concentrations are influenced by the cellular composition of platelet-rich plasma. Am J Sports Med. 2011;39(10):2135–40.
- Riboh JC, Saltzman BM, Yanke AB, Fortier L, Cole BJ. Effect of leukocyte concentration on the efficacy of platelet-rich plasma in the treatment of knee osteoarthritis. Am J Sports Med. 2016;44(3):792–800.

- 36. Hanisch K, Wedderkopp N. Platelet-rich plasma (PRP) treatment of noninsertional Achilles tendinopathy in a two case series: no significant difference in effect between leukocyte-rich and leukocyte-poor PRP. Orthop Res Rev. 2019;11:55.
- (WADA) WA-DA. List of prohibited substances and methods; 2019. https://www.wada-ama.org/en/ content/what-is-prohibited.
- 38. Chahla J, Dean CS, Moatshe G, Pascual-Garrido C, Serra Cruz R, LaPrade RF. Concentrated bone marrow aspirate for the treatment of chondral injuries and osteoarthritis of the knee: a systematic review of outcomes. Orthop J Sports Med. 2016;4(1):2325967115625481.
- 39. Indrawattana N, Chen G, Tadokoro M, Shann LH, Ohgushi H, Tateishi T, et al. Growth factor combination for chondrogenic induction from human mesenchymal stem cell. Biochem Biophys Res Commun. 2004;320(3):914–9.
- 40. Schnabel LV, Mohammed HO, Miller BJ, McDermott WG, Jacobson MS, Santangelo KS, et al. Platelet rich plasma (PRP) enhances anabolic gene expression patterns in flexor digitorum superficialis tendons. J Orthop Res. 2007;25(2):230–40.
- 41. Sampson S, Bemden ABV, Aufiero D. Autologous bone marrow concentrate: review and application of a novel intra-articular orthobiologic for cartilage disease. Phys Sportsmed. 2013;41(3):7–18.
- 42. Hyer CF, Berlet GC, Bussewitz BW, Hankins T, Ziegler HL, Philbin TM. Quantitative assessment of the yield of osteoblastic connective tissue progenitors in bone marrow aspirate from the iliac crest, tibia, and calcaneus. JBJS. 2013;95(14):1312–6.
- 43. Hernigou P, Homma Y, Lachaniette CHF, Poignard A, Allain J, Chevallier N, et al. Benefits of small volume and small syringe for bone marrow aspirations of mesenchymal stem cells. Int Orthop. 2013;37(11):2279–87.
- Caplan AI. Mesenchymal stem cells. J Orthop Res. 1991;9(5):641–50.
- 45. Pittenger MF, Mackay AM, Beck SC, Jaiswal RK, Douglas R, Mosca JD, et al. Multilineage potential of adult human mesenchymal stem cells. Science. 1999;284(5411):143–7.
- 46. Duygulu F, Demirel M, Atalan G, Kaymaz FF, Kocabey Y, Dulgeroglu TC. Effects of intra-articular administration of autologous bone marrow aspirate on healing of full-thickness meniscal tear: an experimental study on sheep. Acta Orthop Traumatol Turc. 2012;46(1):61–7.
- 47. Fortier LA, Potter HG, Rickey EJ, Schnabel LV, Foo LF, Chong LR, et al. Concentrated bone marrow aspirate improves full-thickness cartilage repair compared with microfracture in the equine model. JBJS. 2010;92(10):1927–37.
- 48. Gobbi A, Karnatzikos G, Sankineani SR. Onestep surgery with multipotent stem cells for the treatment of large full-thickness chondral defects of the knee. Am J Sports Med. 2014;42(3): 648–57.

- 49. Kim J-D, Lee GW, Jung GH, Kim CK, Kim T, Park JH, et al. Clinical outcome of autologous bone marrow aspirates concentrate (BMAC) injection in degenerative arthritis of the knee. Eur J Orthop Surg Traumatol. 2014;24(8):1505–11.
- 50. Krych AJ, Nawabi DH, Farshad-Amacker NA, Jones KJ, Maak TG, Potter HG, et al. Bone marrow concentrate improves early cartilage phase maturation of a scaffold plug in the knee: a comparative magnetic resonance imaging analysis to platelet-rich plasma and control. Am J Sports Med. 2016;44(1):91–8.
- Saw K-Y, Hussin P, Loke S-C, Azam M, Chen H-C, Tay Y-G, et al. Articular cartilage regeneration with autologous marrow aspirate and hyaluronic acid: an experimental study in a goat model. Arthroscopy. 2009;25(12):1391–400.
- 52. Young HE, Steele TA, Bray RA, Hudson J, Floyd JA, Hawkins K, et al. Human reserve pluripotent mesenchymal stem cells are present in the connective tissues of skeletal muscle and dermis derived from fetal, adult, and geriatric donors. Anat Rec. 2001;264(1):51–62.
- Asatrian G, Pham D, Hardy WR, James AW, Peault B. Stem cell technology for bone regeneration: current status and potential applications. Stem Cells Cloning. 2015;8:39.
- Weber AE, Mlynarek RA, Cole BJ, Bedi A. Overview on small molecule biologic and genebased treatments in sports medicine. Oper Tech Orthop. 2016;26(2):62–7.
- Pipino C, Pandolfi A. Osteogenic differentiation of amniotic fluid mesenchymal stromal cells and their bone regeneration potential. World J Stem Cells. 2015;7(4):681.
- Miana VV, González EAP. Adipose tissue stem cells in regenerative medicine. Ecancermedicalscience. 2018;12:822.
- 57. Minamide A, Yoshida M, Kawakami M, Yamasaki S, Kojima H, Hashizume H, et al. The use of cultured bone marrow cells in type I collagen gel and porous hydroxyapatite for posterolateral lumbar spine fusion. Spine. 2005;30(10):1134–8.
- 58. Fernandes MBC, Guimarães JAM, Casado PL, dos Santos CA, Gonçalves NN, Ambrósio CE, et al. The effect of bone allografts combined with bone marrow stromal cells on the healing of segmental bone defects in a sheep model. BMC Vet Res. 2014;10(1):36.
- Wakitani S, Goto T, Pineda SJ, Young RG, Mansour JM, Caplan AI, et al. Mesenchymal cell-based repair of large, full-thickness defects of articular cartilage. J Bone Joint Surg Am. 1994;76(4):579–92.
- Dragoo JL, Carlson G, McCormick F, Khan-Farooqi H, Zhu M, Zuk PA, et al. Healing full-thickness cartilage defects using adipose-derived stem cells. Tissue Eng. 2007;13(7):1615–21.
- Chang CH, Kuo TF, Lin FH, Wang JH, Hsu YM, Huang HT, et al. Tissue engineering-based cartilage repair with mesenchymal stem cells in a porcine model. J Orthop Res. 2011;29(12):1874–80.

- 62. Tay LX, Ahmad RE, Dashtdar H, Tay K, Masjuddin T, Ab-Rahim S, et al. Treatment outcomes of alginate-embedded allogenic mesenchymal stem cells versus autologous chondrocytes for the repair of focal articular cartilage defects in a rabbit model. Am J Sports Med. 2012;40(1):83–90.
- 63. Sato M, Uchida K, Nakajima H, Miyazaki T, Guerrero AR, Watanabe S, et al. Direct transplantation of mesenchymal stem cells into the knee joints of Hartley strain Guinea pigs with spontaneous osteoarthritis. Arthritis Res Ther. 2012;14(1):R31.
- 64. Gulotta LV, Kovacevic D, Packer JD, Deng XH, Rodeo SA. Bone marrow–derived mesenchymal stem cells transduced with scleraxis improve rotator cuff healing in a rat model. Am J Sports Med. 2011;39(6):1282–9.
- 65. Yokoya S, Mochizuki Y, Natsu K, Omae H, Nagata Y, Ochi M. Rotator cuff regeneration using a bioabsorbable material with bone marrow–derived mesenchymal stem cells in a rabbit model. Am J Sports Med. 2012;40(6):1259–68.
- 66. Gulotta LV, Kovacevic D, Ehteshami JR, Dagher E, Packer JD, Rodeo SA. Application of bone marrow-derived mesenchymal stem cells in a rotator cuff repair model. Am J Sports Med. 2009;37(11):2126–33.
- 67. Gulotta LV, Kovacevic D, Montgomery S, Ehteshami JR, Packer JD, Rodeo SA. Stem cells genetically modified with the developmental gene MT1-MMP improve regeneration of the supraspinatus tendon-to-bone insertion site. Am J Sports Med. 2010;38(7):1429–37.
- Chen C-H, Chang C-H, Wang K-C, Su C-I, Liu H-T, Yu C-M, et al. Enhancement of rotator cuff tendon– bone healing with injectable periosteum progenitor cells-BMP-2 hydrogel in vivo. Knee Surg Sports Traumatol Arthrosc. 2011;19(9):1597–607.
- 69. Ma R, Schär M, Chen T, Wang H, Wada S, Ju X, et al. Use of human placenta-derived cells in a preclinical model of tendon injury. JBJS. 2019; 101(13):e61.
- Murray IR, Chahla J, Safran MR, Krych AJ, Saris DB, Caplan AI, et al. International expert consensus on a cell therapy communication tool: DOSES. JBJS. 2019;101(10):904–11.
- Hernigou P, Lachaniette CHF, Delambre J, Zilber S, Duffiet P, Chevallier N, et al. Biologic augmentation of rotator cuff repair with mesenchymal stem cells during arthroscopy improves healing and prevents further tears: a case-controlled study. Int Orthop. 2014;38(9):1811–8.
- Ho JO, Sawadkar P, Mudera V. A review on the use of cell therapy in the treatment of tendon disease and injuries. J Tiss Eng. 2014;5:2041731414549678.
- 73. Piuzzi NS, Dominici M, Long M, Pascual-Garrido C, Rodeo S, Huard J, et al. Proceedings of the signature series symposium "cellular therapies for orthopaedics and musculoskeletal disease proven and unproven therapies—promise, facts and fantasy," international society for cellular therapies,

Montreal, Canada, may 2, 2018. Cytotherapy. 2018;20(11):1381–400.

- 74. King D, Yakubek G, Chughtai M, Khlopas A, Saluan P, Mont MA, et al. Quadriceps tendinopathy: a review, part 2—classification, prognosis, and treatment. Ann Transl Med. 2019;7(4).
- Blazina M. Jumper's knee. Orthop Clin North Am. 1973;4:665–78.
- Roels J, Martens M, Mulier J, Burssens A. Patellar tendinitis (jumper's knee). Am J Sports Med. 1978;6(6):362–8.
- Ferretti A, Conteduca F, Camerucci E, Morelli F. Patellar tendinosis: a follow-up study of surgical treatment. JBJS. 2002;84(12):2179–85.
- Lian ØB, Engebretsen L, Bahr R. Prevalence of jumper's knee among elite athletes from different sports: a cross-sectional study. Am J Sports Med. 2005;33(4):561–7.
- Zwerver J, Bredeweg SW, van den Akker-Scheek I. Prevalence of Jumper's knee among nonelite athletes from different sports: a cross-sectional survey. Am J Sports Med. 2011;39(9):1984–8.
- Dragoo JL, Wasterlain AS, Braun HJ, Nead KT. Platelet-rich plasma as a treatment for patellar tendinopathy: a double-blind, randomized controlled trial. Am J Sports Med. 2014;42(3):610–8.
- Vetrano M, Castorina A, Vulpiani MC, Baldini R, Pavan A, Ferretti A. Platelet-rich plasma versus focused shock waves in the treatment of jumper's knee in athletes. Am J Sports Med. 2013;41(4):795–803.
- Kon E, Filardo G, Delcogliano M, Presti ML, Russo A, Bondi A, et al. Platelet-rich plasma: new clinical application: a pilot study for treatment of jumper's knee. Injury. 2009;40(6):598–603.
- Filardo G, Kon E, Della Villa S, Vincentelli F, Fornasari PM, Marcacci M. Use of platelet-rich plasma for the treatment of refractory jumper's knee. Int Orthop. 2010;34(6):909–15.
- 84. Ferrero G, Fabbro E, Orlandi D, Martini C, Lacelli F, Serafini G, et al. Ultrasound-guided injection of platelet-rich plasma in chronic Achilles and patellar tendinopathy. J Ultrasound. 2012;15(4): 260–6.
- 85. Gosens T, Den Oudsten BL, Fievez E, van't Spijker P, Fievez A. Pain and activity levels before and after platelet-rich plasma injection treatment of patellar tendinopathy: a prospective cohort study and the influence of previous treatments. Int Orthop. 2012;36(9):1941–6.
- van Ark M, Zwerver J, van den Akker-Scheek I. Injection treatments for patellar tendinopathy. Br J Sports Med. 2011;45(13):1068–76.
- Volpi P, Quaglia A, Schoenhuber H, Melegati G, Corsi M, Banfi G. Growth factors in the management of sport-induced tendinopathies: results after 24 months from treatment. A pilot study. J Sports Med Phys Fitness. 2010;50(4):494–500.
- Volpi P, Marinoni L, Bait C, De Girolamo L, Schoenhuber H. Treatment of chronic patellar ten-

dinosis with buffered platelet rich plasma: a preliminary study. 2007.

- 89. Charousset C, Zaoui A, Bellaiche L, Bouyer B. Are multiple platelet-rich plasma injections useful for treatment of chronic patellar tendinopathy in athletes? A prospective study. Am J Sports Med. 2014;42(4):906–11.
- Ni M, Lui PPY, Rui YF, Lee YW, Lee YW, Tan Q, et al. Tendon-derived stem cells (TDSCs) promote tendon repair in a rat patellar tendon window defect model. J Orthop Res. 2012;30(4):613–9.
- Pascual-Garrido C, Rolón A, Makino A. Treatment of chronic patellar tendinopathy with autologous bone marrow stem cells: a 5-year-followup. Stem Cells Int. 2012;2012.
- Clarke AW, Alyas F, Morris T, Robertson CJ, Bell J, Connell DA. Skin-derived tenocyte-like cells for the treatment of patellar tendinopathy. Am J Sports Med. 2011;39(3):614–23.
- 93. Solchaga LA, Bendele A, Shah V, Snel LB, Kestler HK, Dines JS, et al. Comparison of the effect of intra-tendon applications of recombinant human platelet-derived growth factor-BB, platelet-rich plasma, steroids in a rat achilles tendon collagenase model. J Orthop Res. 2014;32(1):145–50.
- 94. Kearney R, Parsons N, Costa M. Achilles tendinopathy management: a pilot randomised controlled trial comparing platelet-rich plasma injection with an eccentric loading programme. Bone Joint Res. 2013;2(10):227–32.
- Kearney RS, Parsons N, Metcalfe D, Costa ML. Injection therapies for Achilles tendinopathy. Cochrane Database Syst Rev. 2015(5).
- 96. Lin M-T, Chiang C-F, Wu C-H, Hsu H-H, Tu Y-K. Meta-analysis comparing autologous bloodderived products (including platelet-rich plasma) injection versus placebo in patients with Achilles tendinopathy. Arthroscopy. 2018;34(6):1966–75.e5.
- 97. de Jonge S, de Vos RJ, Weir A, van Schie HT, Bierma-Zeinstra SM, Verhaar JA, et al. One-year follow-up of platelet-rich plasma treatment in chronic Achilles tendinopathy: a double-blind randomized placebo-controlled trial. Am J Sports Med. 2011;39(8):1623–30.
- 98. Krogh TP, Ellingsen T, Christensen R, Jensen P, Fredberg U. Ultrasound-guided injection therapy of Achilles tendinopathy with platelet-rich plasma or saline: a randomized, blinded, placebo-controlled trial. Am J Sports Med. 2016;44(8):1990–7.
- 99. Boesen AP, Hansen R, Boesen MI, Malliaras P, Langberg H. Effect of high-volume injection, platelet-rich plasma, and sham treatment in chronic midportion Achilles tendinopathy: a randomized double-blinded prospective study. Am J Sports Med. 2017;45(9):2034–43.
- 100. Usuelli FG, Grassi M, Maccario C, Lanfranchi L, Montrasio UA, de Girolamo L. Intratendinous adipose-derived stromal vascular fraction (SVF) injection provides a safe, efficacious treatment for Achilles tendinopathy: results of a randomized con-

trolled clinical trial at a 6-month follow-up. Knee Surg Sports Traumatol Arthrosc. 2018;26(7):2000–10.

- 101. Trofa DP, Miller JC, Jang ES, Woode DR, Greisberg JK, Vosseller JT. Professional athletes' return to play and performance after operative repair of an Achilles tendon rupture. Am J Sports Med. 2017;45(12):2864–71.
- 102. Amin NH, Old AB, Tabb LP, Garg R, Toossi N, Cerynik DL. Performance outcomes after repair of complete Achilles tendon ruptures in National Basketball Association players. Am J Sports Med. 2013;41(8):1864–8.
- 103. Allahverdi A, Sharifi D, Takhtfooladi MA, Hesaraki S, Khansari M, Dorbeh SS. Evaluation of low-level laser therapy, platelet-rich plasma, and their combination on the healing of Achilles tendon in rabbits. Lasers Med Sci. 2015;30(4):1305–13.
- 104. Chen L, Dong SW, Liu JP, Tao X, Tang KL, Xu JZ. Synergy of tendon stem cells and plateletrich plasma in tendon healing. J Orthop Res. 2012;30(6):991–7.
- 105. Cummings SH, Grande DA, Hee CK, Kestler HK, Roden CM, Shah NV, et al. Effect of recombinant human platelet-derived growth factor-BB-coated sutures on Achilles tendon healing in a rat model: a histological and biomechanical study. J Tiss Eng. 2012;3(1):2041731412453577.
- 106. Kaux JF, Drion PV, Colige A, Pascon F, Libertiaux V, Hoffmann A, et al. Effects of platelet-rich plasma (PRP) on the healing of a chilles tendons of rats. Wound Repair Regen. 2012;20(5):748–56.
- 107. Kim HJ, Nam H-W, Hur C-Y, Park M, Yang HS, Kim B-S, et al. The effect of platelet rich plasma from bone marrow aspirate with added bone morphogenetic protein-2 on the Achilles tendon-bone junction in rabbits. Clin Orthop Surg. 2011;3(4): 325–31.
- 108. Lyras DN, Kazakos K, Georgiadis G, Mazis G, Middleton R, Richards S, et al. Does a single application of PRP alter the expression of IGF-I in the early phase of tendon healing? J Foot Ankle Surg. 2011;50(3):276–82.
- 109. Lyras DN, Kazakos K, Tryfonidis M, Agrogiannis G, Botaitis S, Kokka A, et al. Temporal and spatial expression of TGF-β1 in an Achilles tendon section model after application of platelet-rich plasma. Foot Ankle Surg. 2010;16(3):137–41.
- 110. Virchenko O, Aspenberg P. How can one platelet injection after tendon injury lead to a stronger tendon after 4 weeks?: interplay between early regeneration and mechanical stimulation. Acta Orthop. 2006;77(5):806–12.
- 111. Yuksel S, Guleç MA, Gultekin MZ, Adanır O, Caglar A, Beytemur O, et al. Comparison of the early period effects of bone marrow-derived mesenchymal stem cells and platelet-rich plasma on the Achilles tendon ruptures in rats. Connect Tissue Res. 2016;57(5):360–73.
- Aspenberg P. Platelet concentrates and Achilles tendon healing. J Orthop Res. 2013;31(9):1500.

- 113. Andersson T, Eliasson P, Hammerman M, Sandberg O, Aspenberg P. Low-level mechanical stimulation is sufficient to improve tendon healing in rats. J Appl Physiol. 2012;113(9):1398–402.
- 114. Kraus T, Imhoff F, Reinert J, Wexel G, Wolf A, Hirsch D, et al. Stem cells and bFGF in tendon healing: effects of lentiviral gene transfer and longterm follow-up in a rat Achilles tendon defect model. BMC Musculoskelet Disord. 2016;17(1):148.
- 115. Schepull T, Kvist J, Norrman H, Trinks M, Berlin G, Aspenberg P. Autologous platelets have no effect on the healing of human achilles tendon ruptures: a randomized single-blind study. Am J Sports Med. 2011;39(1):38–47.
- 116. De Carli A, Lanzetti RM, Ciompi A, Lupariello D, Vadalà A, Argento G, et al. Can platelet-rich plasma have a role in Achilles tendon surgical repair? Knee Surg Sports Traumatol Arthrosc. 2016;24(7):2231–7.
- 117. Sánchez M, Anitua E, Azofra J, Andía I, Padilla S, Mujika I. Comparison of surgically repaired Achilles tendon tears using platelet-rich fibrin matrices. Am J Sports Med. 2007;35(2):245–51.
- 118. Zou J, Mo X, Shi Z, Li T, Xue J, Mei G, et al. A prospective study of platelet-rich plasma as biological augmentation for acute Achilles tendon rupture repair. Biomed Res Int. 2016;2016.
- 119. Stein BE, Stroh DA, Schon LC. Outcomes of acute Achilles tendon rupture repair with bone marrow aspirate concentrate augmentation. Int Orthop. 2015;39(5):901–5.
- Losito JM. Basketball and volleyball. In: Athletic footwear and Orthoses in sports medicine. Berlin: Springer; 2017. p. 381–7.
- 121. Daffé M, Kivandat D, Dembélé B. Epidemiological study of Technopaties in amateur basketball players. Orthop Traumatol Sports Med Int J. 2018;1:17–20.
- 122. Sobhani S, Dekker R, Postema K, Dijkstra PU. Epidemiology of ankle and foot overuse injuries in sports: a systematic review. Scand J Med Sci Sports. 2013;23(6):669–86.
- 123. Chen Y, Li JX, Hong Y, Wang L. Plantar stressrelated injuries in male basketball players: variations on plantar loads during different maximum-effort maneuvers. Biomed Res Int. 2018;2018.
- 124. Pau M, Ciuti C. Stresses in the plantar region for long-and short-range throws in women basketball players. Eur J Sport Sci. 2013;13(5):575–81.
- 125. Petraglia F, Ramazzina I, Costantino C. Plantar fasciitis in athletes: diagnostic and treatment strategies. A systematic review. Muscles Ligaments Tendons J. 2017;7(1):107.
- 126. Elizondo-Rodriguez J, Araujo-Lopez Y, Moreno-Gonzalez JA, Cardenas-Estrada E, Mendoza-Lemus O, Acosta-Olivo C. A comparison of botulinum toxin a and intralesional steroids for the treatment of plantar fasciitis: a randomized, double-blinded study. Foot Ankle Int. 2013;34(1):8–14.
- 127. Monto RR. Platelet-rich plasma efficacy versus corticosteroid injection treatment for chronic severe plantar fasciitis. Foot Ankle Int. 2014;35(4):313–8.

- 128. Le AD, Enweze L, DeBaun MR, Dragoo JL. Plateletrich plasma. Clin Sports Med. 2019;38(1):17–44.
- 129. Hanselman AE, Tidwell JE, Santrock RD. Cryopreserved human amniotic membrane injection for plantar fasciitis: a randomized, controlled, double-blind pilot study. Foot Ankle Int. 2015;36(2):151–8.
- Werber B. Amniotic tissues for the treatment of chronic plantar fasciosis and Achilles tendinosis. J Sports Med. 2015;2015.
- 131. Zelen CM, Poka A, Andrews J. Prospective, randomized, blinded, comparative study of injectable micronized dehydrated amniotic/chorionic membrane allograft for plantar fasciitis—a feasibility study. Foot Ankle Int. 2013;34(10):1332–9.
- 132. Cazzell S, Stewart J, Agnew PS, Senatore J, Walters J, Murdoch D, et al. Randomized controlled trial of micronized dehydrated human amnion/chorion membrane (dHACM) injection compared to placebo for the treatment of plantar fasciitis. Foot Ankle Int. 2018;39(10):1151–61.
- 133. Johnson JE, Klein SE, Putnam RM. Corticosteroid injections in the treatment of foot & ankle disorders: an AOFAS survey. Foot Ankle Int. 2011; 32(4):394–9.
- 134. de Cesar NC, da Fonseca LF, Nascimento FS, O'Daley AE, Tan EW, Dein EJ, et al. ☆ diagnostic and therapeutic injections of the foot and ankle—an overview. Foot Ankle Surg. 2018;24(2):99–106.
- 135. Schulhofer SD. Short-term benefits of ultrasoundguided corticosteroid injection in plantar fasciitis. Clin J Sport Med. 2013;23(1):83–4.
- Li Z, Xia C, Yu A, Qi B. Ultrasound-versus palpationguided injection of corticosteroid for plantar fasciitis: a meta-analysis. PLoS One. 2014;9(3):e92671.
- Acevedo JI, Beskin JL. Complications of plantar fascia rupture associated with corticosteroid injection. Foot Ankle Int. 1998;19(2):91–7.
- 138. Leach R, Jones R, Silva T. Rupture of the plantar fascia in athletes. JBJS. 1978;60(4):537–9.
- Ahstrom JRJP. Spontaneous rupture of the plantar fascia. Am J Sports Med. 1988;16(3):306–7.
- Neufeld SK, Cerrato R. Plantar fasciitis: evaluation and treatment. JAAOS. 2008;16(6):338–46.
- 141. Acosta-Olivo C, Elizondo-Rodriguez J, Lopez-Cavazos R, Vilchez-Cavazos F, Simental-Mendia M, Mendoza-Lemus O. Plantar fasciitis—a comparison of treatment with intralesional steroids versus platelet-rich plasma: a randomized, blinded study. J Am Podiatr Med Assoc. 2017;107(6):490–6.
- 142. Jain K, Murphy PN, Clough TM. Platelet rich plasma versus corticosteroid injection for plantar fasciitis: a comparative study. Foot. 2015;25(4):235–7.
- 143. Mahindra P, Yamin M, Selhi HS, Singla S, Soni A. Chronic plantar fasciitis: effect of platelet-rich plasma, corticosteroid, and placebo. Orthopedics. 2016;39(2):e285–e9.
- 144. Sherpy NA, Hammad MA, Hagrass HA, Samir H, Abu-ElMaaty SE, Mortada MA. Local injection of autologous platelet rich plasma compared to cortico-

steroid treatment of chronic plantar fasciitis patients: a clinical and ultrasonographic follow-up study. Egypt Rheumatol. 2016;38(3):247–52.

- 145. Tiwari M, Bhargava R. Platelet rich plasma therapy: a comparative effective therapy with promising results in plantar fasciitis. J Clin Orthop Trauma. 2013;4(1):31–5.
- 146. Vahdatpour B, Kianimehr L, Moradi A, Haghighat S. Beneficial effects of platelet-rich plasma on improvement of pain severity and physical disability in patients with plantar fasciitis: a randomized trial. Adv Biomed Res. 2016;5.
- 147. Akşahin E, Doğruyol D, Yüksel HY, Hapa O, Doğan Ö, Çelebi L, et al. The comparison of the effect of corticosteroids and platelet-rich plasma (PRP) for the treatment of plantar fasciitis. Arch Orthop Trauma Surg. 2012;132(6):781–5.
- 148. Jain SK, Suprashant K, Kumar S, Yadav A, Kearns SR. Comparison of plantar fasciitis injected with platelet-rich plasma vs corticosteroids. Foot Ankle Int. 2018;39(7):780–6.
- 149. Omar AS, Ibrahim ME, Ahmed AS, Said M. Local injection of autologous platelet rich plasma and corticosteroid in treatment of lateral epicondylitis and plantar fasciitis: randomized clinical trial. Egypt Rheumatol. 2012;34(2):43–9.
- 150. Shetty VD, Dhillon M, Hegde C, Jagtap P, Shetty S. A study to compare the efficacy of corticosteroid therapy with platelet-rich plasma therapy in recalcitrant plantar fasciitis: a preliminary report. Foot Ankle Surg. 2014;20(1):10–3.
- 151. Say F, Gürler D, Inkaya E, Bülbül M. Comparison of platelet-rich plasma and steroid injection in the treatment of plantar fasciitis. Acta Orthop Traumatol Turc. 2014;48(6):667–72.
- 152. Puri VP, Gaur AK. A comparative study between local injection of autologous platelet rich plasma and injection of corticosteroid in functional improvement of plantar fasciitis. Int Surg J. 2019;6(3):653–7.
- 153. Shetty SH, Dhond A, Arora M, Deore S. Plateletrich plasma has better Long-term results than corticosteroids or placebo for chronic plantar fasciitis: randomized control trial. J Foot Ankle Surg. 2019;58(1):42–6.
- 154. Singh P, Madanipour S, Bhamra JS, Gill I. A systematic review and meta-analysis of platelet-rich plasma versus corticosteroid injections for plantar fasciopathy. Int Orthop. 2017;41(6):1169–81.
- 155. Yang W-y, Han Y-h, Cao X-w, Pan J-k, Zeng L-f, Lin J-t, et al. Platelet-rich plasma as a treatment for plantar fasciitis: a meta-analysis of randomized controlled trials. Medicine. 2017;96(44).
- 156. Malahias M-A, Mavrogenis AF, Nikolaou VS, Megaloikonomos PD, Kazas ST, Chronopoulos E, et al. Similar effect of ultrasound-guided plateletrich plasma versus platelet-poor plasma injections for chronic plantar fasciitis. Foot. 2019;38:30–3.
- 157. Kesikburun S, Tan AK, Yılmaz B, Yaşar E, Yazıcıoğlu K. Platelet-rich plasma injections in the treatment of chronic rotator cuff tendinopathy: a randomized con-

trolled trial with 1-year follow-up. Am J Sports Med. 2013;41(11):2609–16.

- Ilhanli I, Guder N, Gul M. Platelet-rich plasma treatment with physical therapy in chronic partial supraspinatus tears. Iran Red Crescent Med J. 2015;17(9).
- 159. D-w R, Park G-Y, Kim Y-K, Kim MT, Lee SC. Comparison of the therapeutic effects of ultrasound-guided platelet-rich plasma injection and dry needling in rotator cuff disease: a randomized controlled trial. Clin Rehabil. 2013;27(2):113–22.
- 160. Nejati P, Ghahremaninia A, Naderi F, Gharibzadeh S, Mazaherinezhad A. Treatment of subacromial impingement syndrome: platelet-rich plasma or exercise therapy? A randomized controlled trial. Orthop J Sports Med. 2017;5(5):2325967117702366.
- 161. Hurley ET, Hannon CP, Pauzenberger L, Fat DL, Moran CJ, Mullett H. Nonoperative treatment of rotator cuff disease with platelet-rich plasma: a systematic review of randomized controlled trials. Arthroscopy. 2019.
- 162. Zhang Z, Wang Y, Sun J. The effect of platelet-rich plasma on arthroscopic double-row rotator cuff repair: a clinical study with 12-month follow-up. Acta Orthop Traumatol Turc. 2016;50(2):191–7.
- 163. Flury M, Rickenbacher D, Schwyzer H-K, Jung C, Schneider MM, Stahnke K, et al. Does pure platelet-rich plasma affect postoperative clinical outcomes after arthroscopic rotator cuff repair? A randomized controlled trial. Am J Sports Med. 2016;44(8):2136–46.
- 164. Pandey V, Bandi A, Madi S, Agarwal L, Acharya KK, Maddukuri S, et al. Does application of moderately concentrated platelet-rich plasma improve clinical and structural outcome after arthroscopic repair of medium-sized to large rotator cuff tear? A randomized controlled trial. J Shoulder Elb Surg. 2016;25(8):1312–22.
- 165. Zumstein MA, Rumian A, Thélu CÉ, Lesbats V, O'Shea K, Schaer M, et al. SECEC research Grant 2008 II: use of platelet-and leucocyte-rich fibrin (L-PRF) does not affect late rotator cuff tendon healing: a prospective randomized controlled study. J Shoulder Elb Surg. 2016;25(1):2–11.
- 166. Carr AJ, Murphy R, Dakin SG, Rombach I, Wheway K, Watkins B, et al. Platelet-rich plasma injection with arthroscopic acromioplasty for chronic rotator cuff tendinopathy: a randomized controlled trial. Am J Sports Med. 2015;43(12):2891–7.
- 167. Wang A, McCann P, Colliver J, Koh E, Ackland T, Joss B, et al. Do postoperative platelet-rich plasma injections accelerate early tendon healing and functional recovery after arthroscopic supraspinatus repair? A randomized controlled trial. Am J Sports Med. 2015;43(6):1430–7.
- 168. Hak A, Rajaratnam K, Ayeni OR, Moro J, Peterson D, Sprague S, et al. A double-blinded placebo randomized controlled trial evaluating short-term efficacy of platelet-rich plasma in reducing postoperative pain after arthroscopic rotator cuff repair: a pilot study. Sports Health. 2015;7(1):58–66.

- 169. Werthel J-D, Pelissier A, Massin P, Boyer P, Valenti P. Arthroscopic double row cuff repair with suturebridging and autologous conditioned plasma injection: functional and structural results. Int J Should Surg. 2014;8(4):101.
- 170. Malavolta EA, Gracitelli MEC, Ferreira Neto AA, Assunção JH, Bordalo-Rodrigues M, de Camargo OP. Platelet-rich plasma in rotator cuff repair: a prospective randomized study. Am J Sports Med. 2014;42(10):2446–54.
- 171. Zumstein MA, Rumian A, Lesbats V, Schaer M, Boileau P. Increased vascularization during early healing after biologic augmentation in repair of chronic rotator cuff tears using autologous leukocyteand platelet-rich fibrin (L-PRF): a prospective randomized controlled pilot trial. J Shoulder Elb Surg. 2014;23(1):3–12.
- 172. Jo CH, Shin JS, Lee YG, Shin WH, Kim H, Lee SY, et al. Platelet-rich plasma for arthroscopic repair of large to massive rotator cuff tears: a randomized, single-blind, parallel-group trial. Am J Sports Med. 2013;41(10):2240–8.
- 173. ANTUñA S, Barco R, Martinez Diez JM, Sanchez Marquez JM. Platelet-rich fibrin in arthroscopic repair of massive rotator cuff tears: a prospective randomized pilot clinical trial. Acta Orthop Belg. 2013;79(1):25–30.
- 174. Castricini R, Longo UG, De Benedetto M, Panfoli N, Pirani P, Zini R, et al. Platelet-rich plasma augmentation for arthroscopic rotator cuff repair: a randomized controlled trial. Am J Sports Med. 2011;39(2):258–65.
- 175. Randelli PS, Arrigoni P, Cabitza P, Volpi P, Maffulli N. Autologous platelet rich plasma for arthroscopic rotator cuff repair. A pilot study. Disabil Rehabil. 2008;30(20–22):1584–9.
- 176. Rodeo SA, Delos D, Williams RJ, Adler RS, Pearle A, Warren RF. The effect of platelet-rich fibrin matrix on rotator cuff tendon healing: a prospective, randomized clinical study. Am J Sports Med. 2012;40(6):1234–41.
- 177. Gumina S, Campagna V, Ferrazza G, Giannicola G, Fratalocchi F, Milani A, et al. Use of plateletleukocyte membrane in arthroscopic repair of large rotator cuff tears: a prospective randomized study. JBJS. 2012;94(15):1345–52.
- 178. Weber SC, Kauffman JI, Parise C, Weber SJ, Katz SD. Platelet-rich fibrin matrix in the management of arthroscopic repair of the rotator cuff: a prospective, randomized, double-blinded study. Am J Sports Med. 2013;41(2):263–70.
- 179. Holtby R, Christakis M, Maman E, MacDermid JC, Dwyer T, Athwal GS, et al. Impact of platelet-rich plasma on arthroscopic repair of small-to mediumsized rotator cuff tears: a randomized controlled trial. Orthop J Sports Med. 2016;4(9):2325967116665595.
- 180. Jo CH, Shin JS, Shin WH, Lee SY, Yoon KS, Shin S. Platelet-rich plasma for arthroscopic repair of medium to large rotator cuff tears: a randomized controlled trial. Am J Sports Med. 2015;43(9):2102–10.

- 181. Ebert JR, Wang A, Smith A, Nairn R, Breidahl W, Zheng MH, et al. A midterm evaluation of postoperative platelet-rich plasma injections on arthroscopic supraspinatus repair: a randomized controlled trial. Am J Sports Med. 2017;45(13):2965–74.
- 182. D'Ambrosi R, Palumbo F, Paronzini A, Ragone V, Facchini R. Platelet-rich plasma supplementation in arthroscopic repair of full-thickness rotator cuff tears: a randomized clinical trial. Musculoskelet Surg. 2016;100(1):25–32.
- 183. Saltzman BM, Jain A, Campbell KA, Mascarenhas R, Romeo AA, Verma NN, et al. Does the use of platelet-rich plasma at the time of surgery improve

clinical outcomes in arthroscopic rotator cuff repair when compared with control cohorts? A systematic review of meta-analyses. Arthroscopy. 2016;32(5):906–18.

- 184. Filardo G, Di Matteo B, Kon E, Merli G, Marcacci M. Platelet-rich plasma in tendon-related disorders: results and indications. Knee Surg Sports Traumatol Arthrosc. 2018;26(7):1984–99.
- 185. Kim SJ, Kim EK, Kim SJ. Effects of bone marrow aspirate concentrate and platelet-rich plasma on patients with partial tear of the rotator cuff tendon. J Orthop Surg Res. 2018;13(1):1.